

ERyMEs inflamatorias y autoinmunes

Punto de vista clínico

Dr. Antonio Juan

Menorca. 6 de Octubre de 2017

Objetivo de la presentación

- ◉ Mostrar imágenes clínicas de EAIS
- ◉ Detalles del DD entre enfermedades reumáticas prevalentes
 - Inflamatoria vs mecánica
- ◉ Radiología típica de diferentes ERyMEs

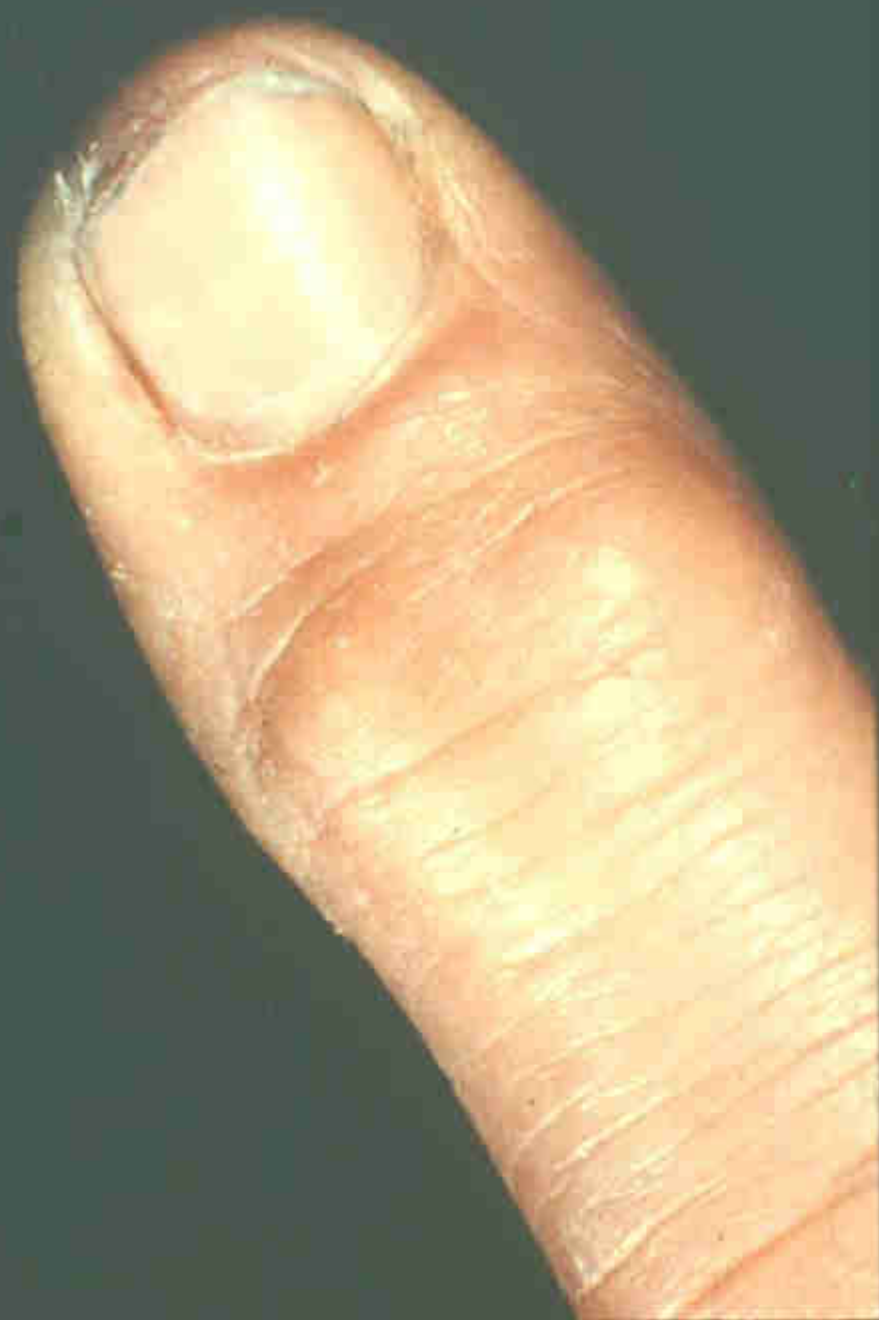

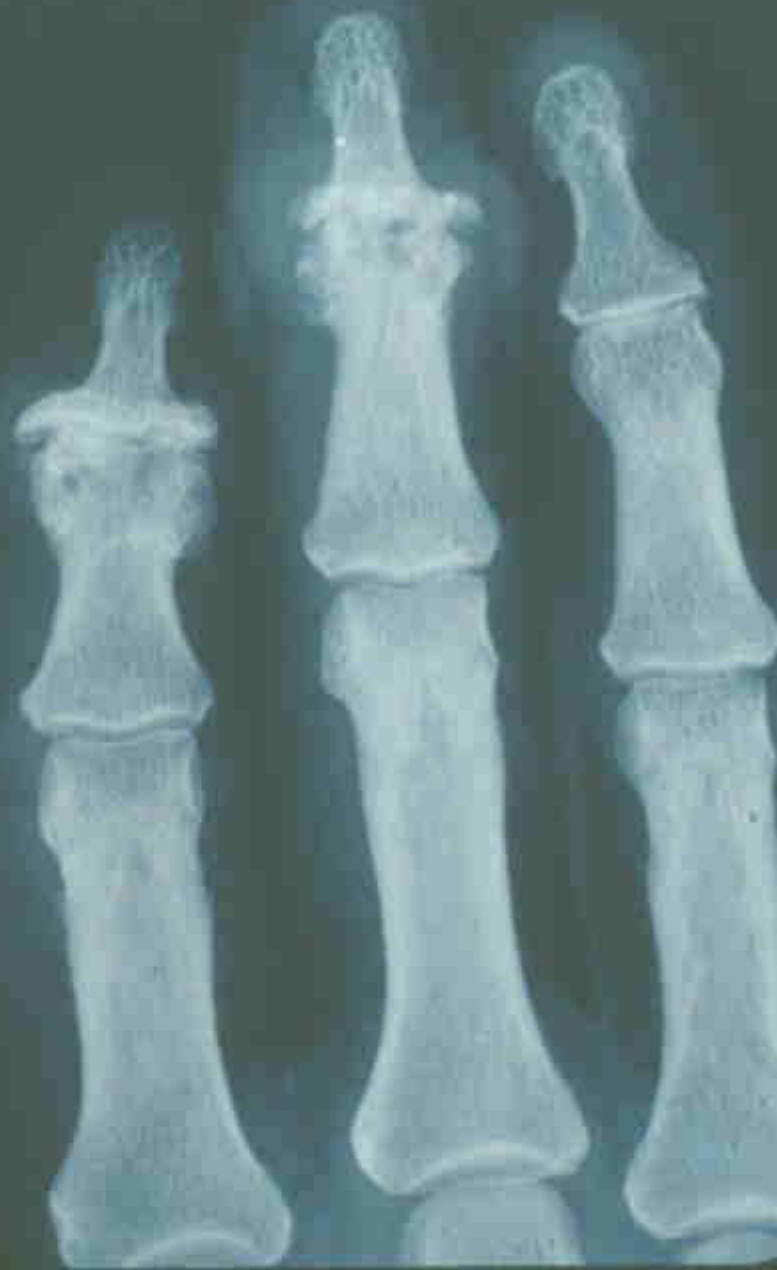

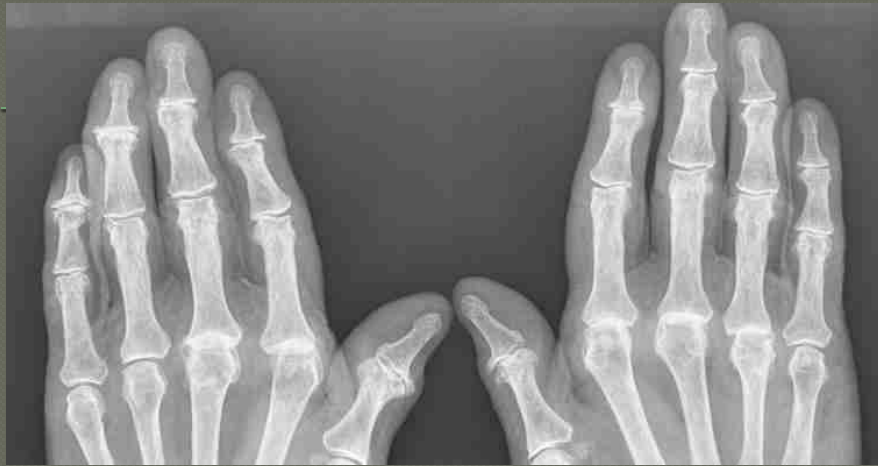

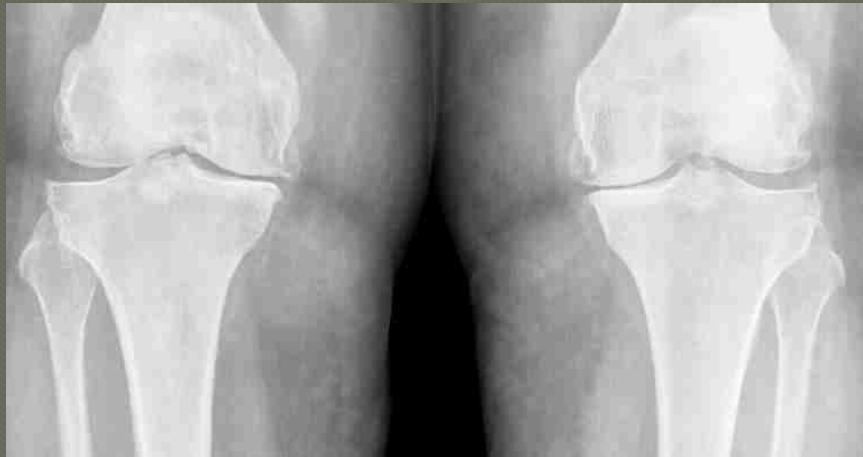

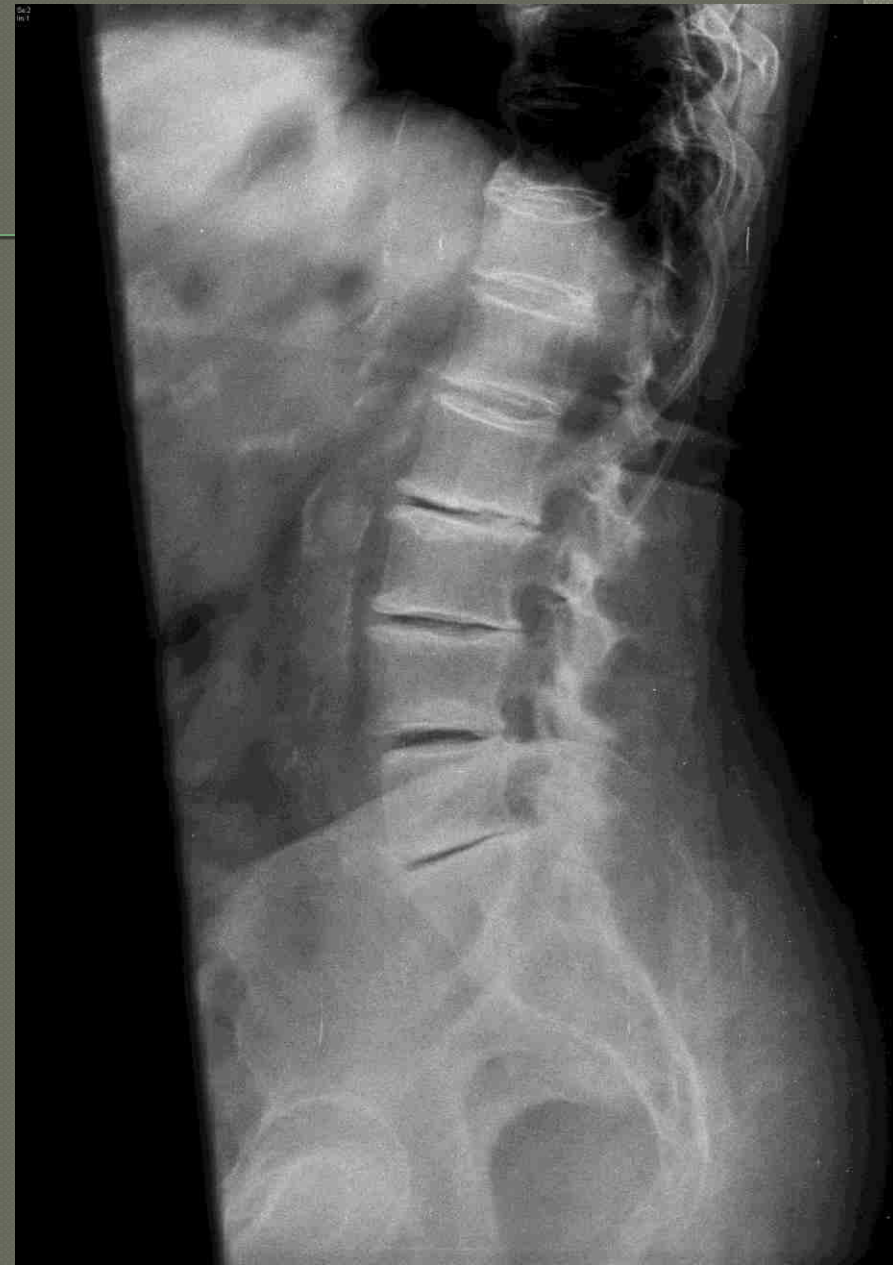

I

29









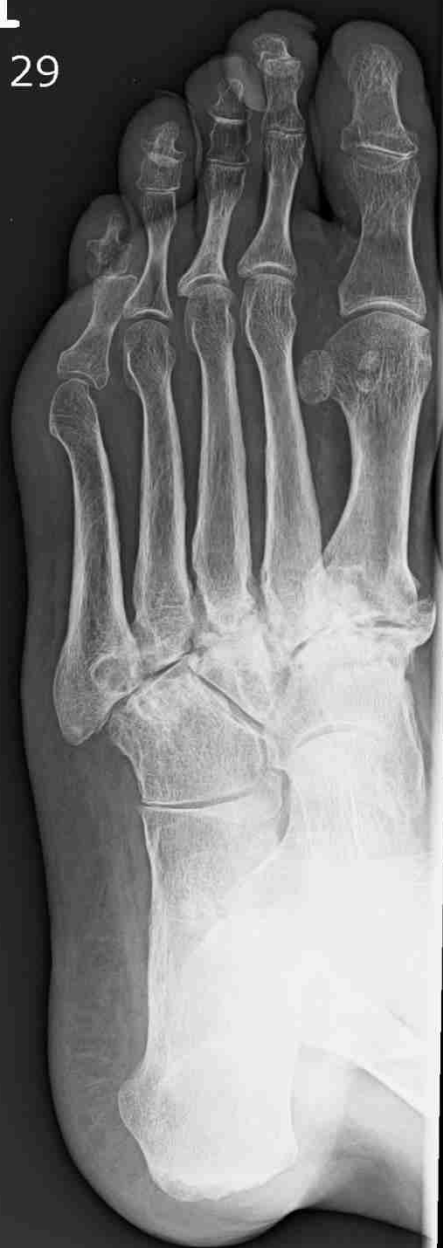

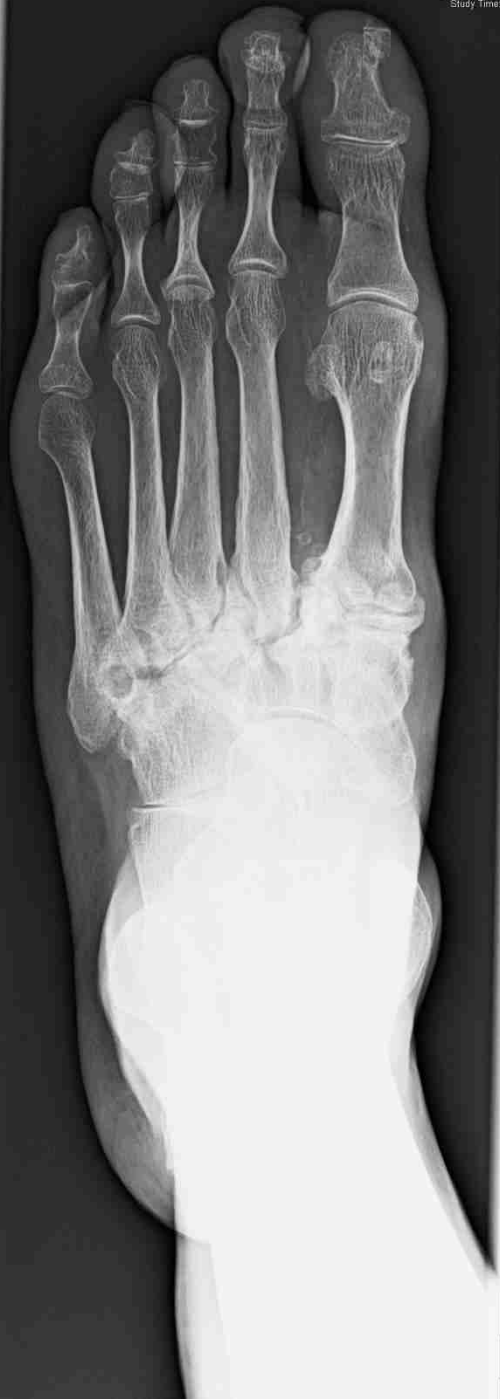

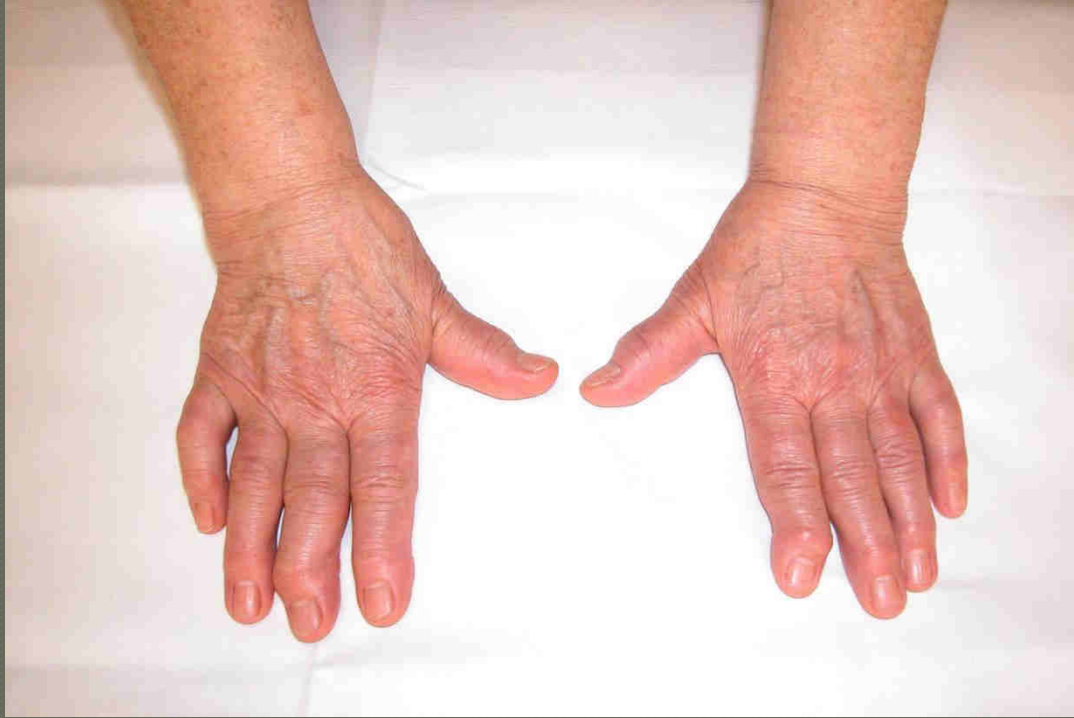

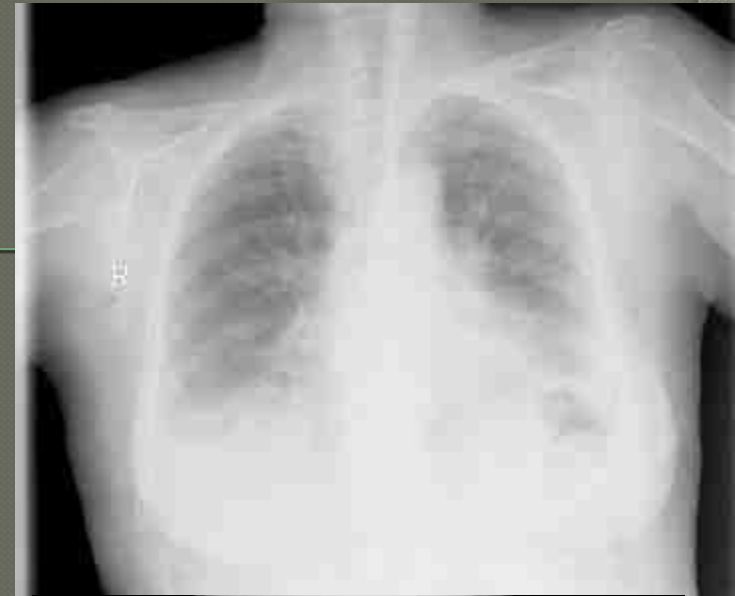

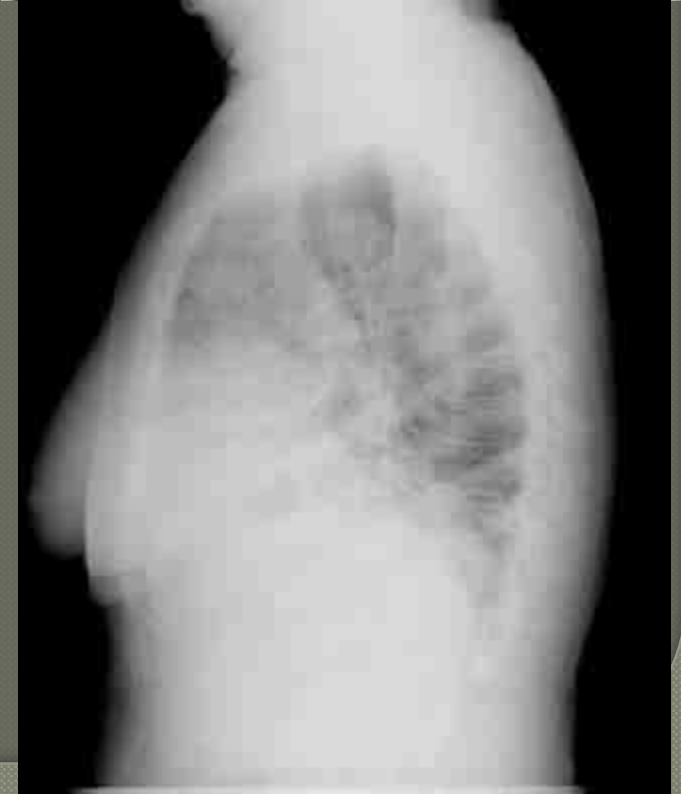

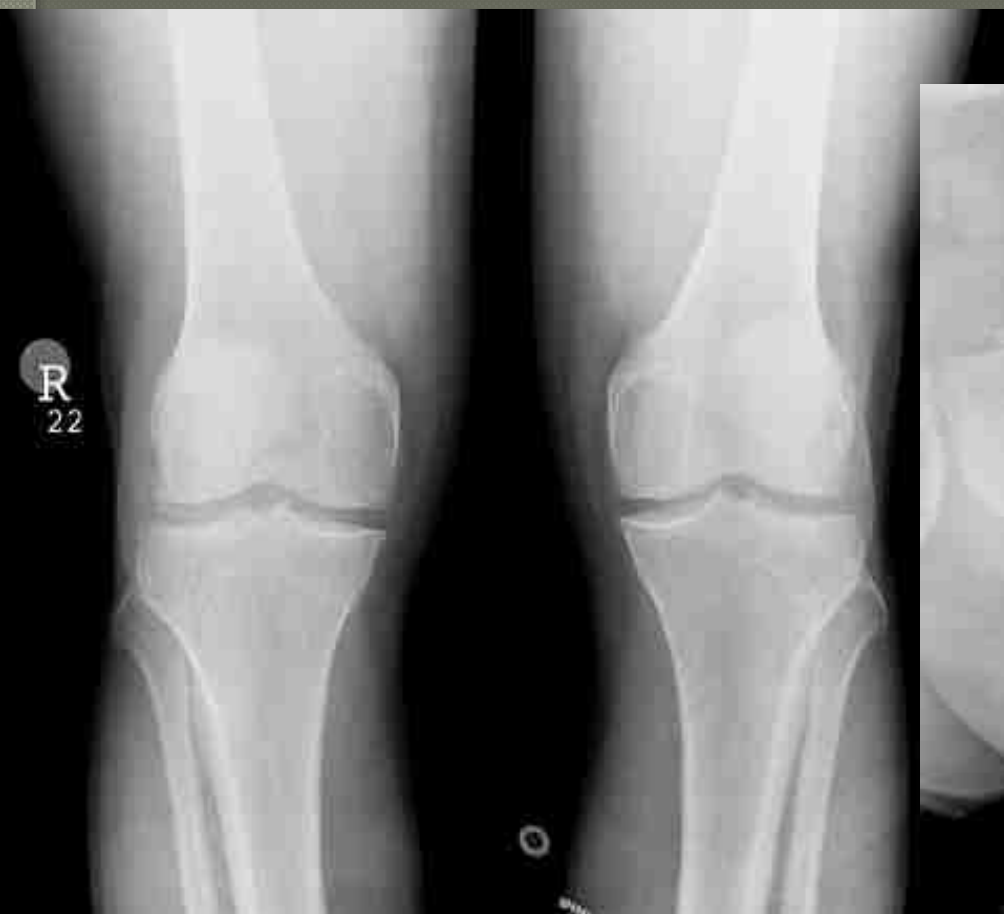

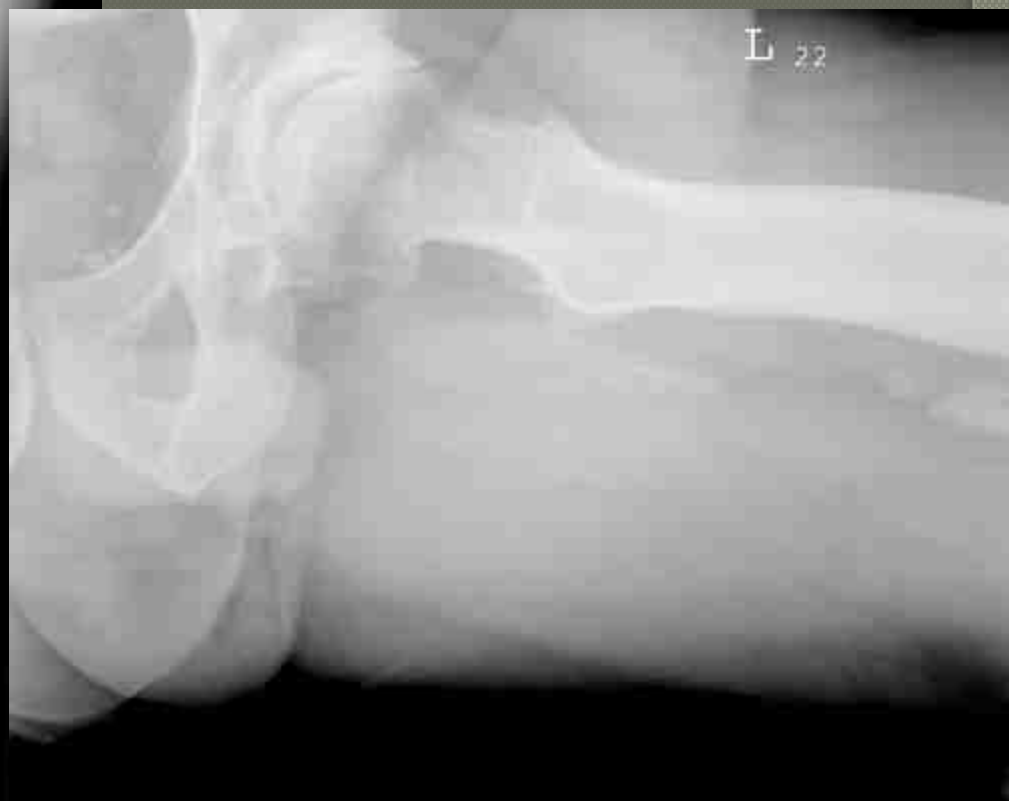

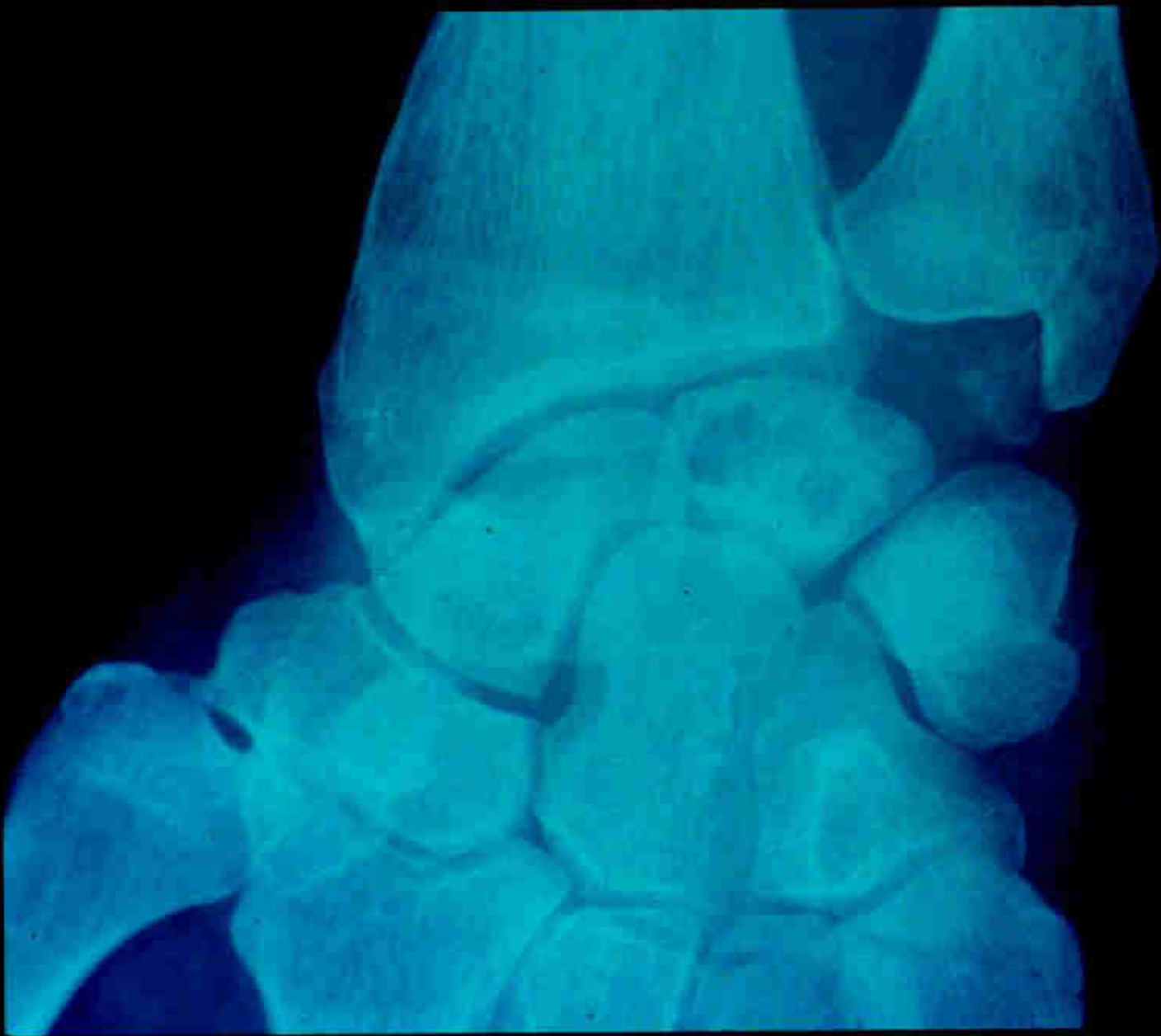

Set 1
Ref

WGA
D

L-FRANC800
Study Date: 08/11/2013
Study Time: 22:35:51
MRN#

I



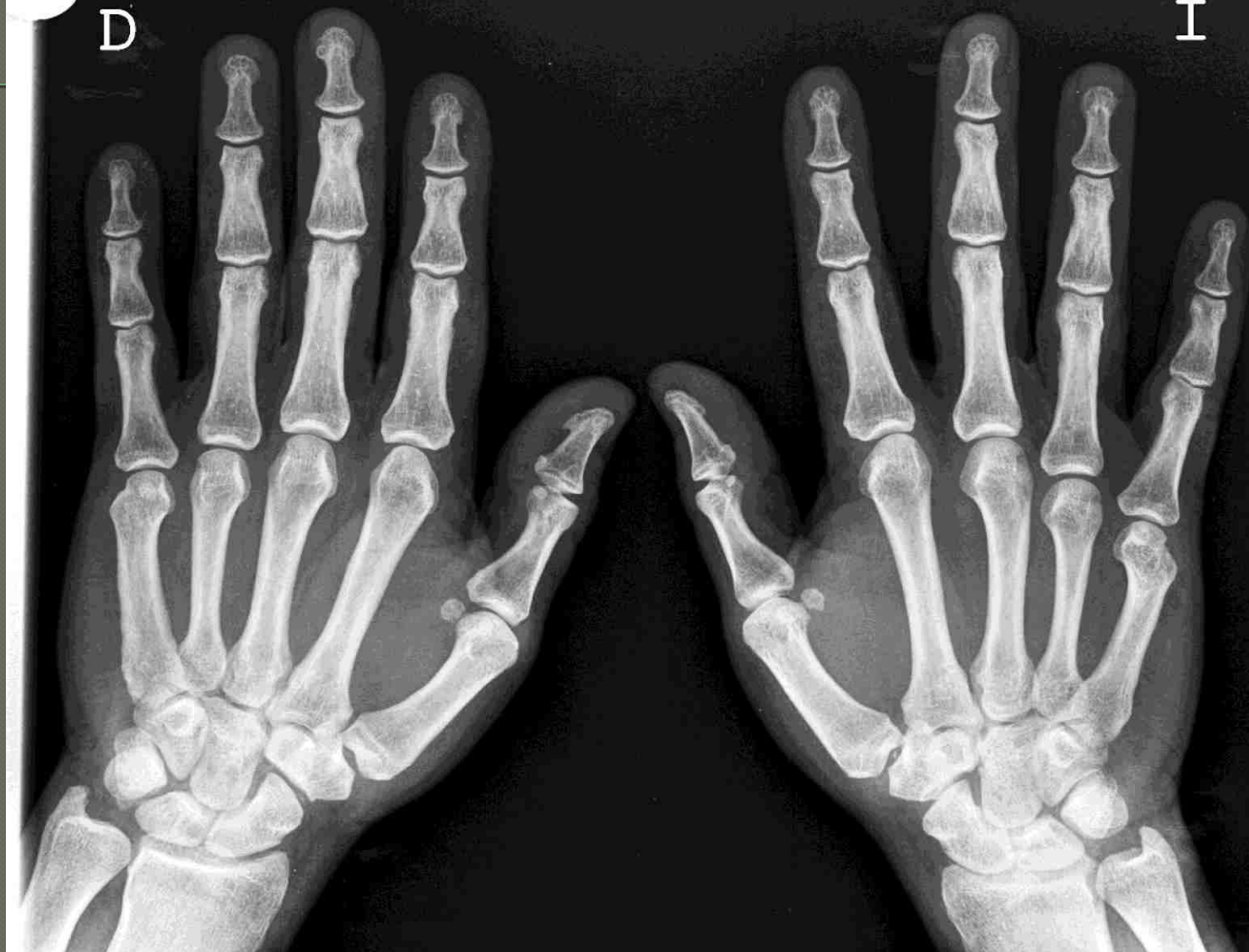

C2187
V0294





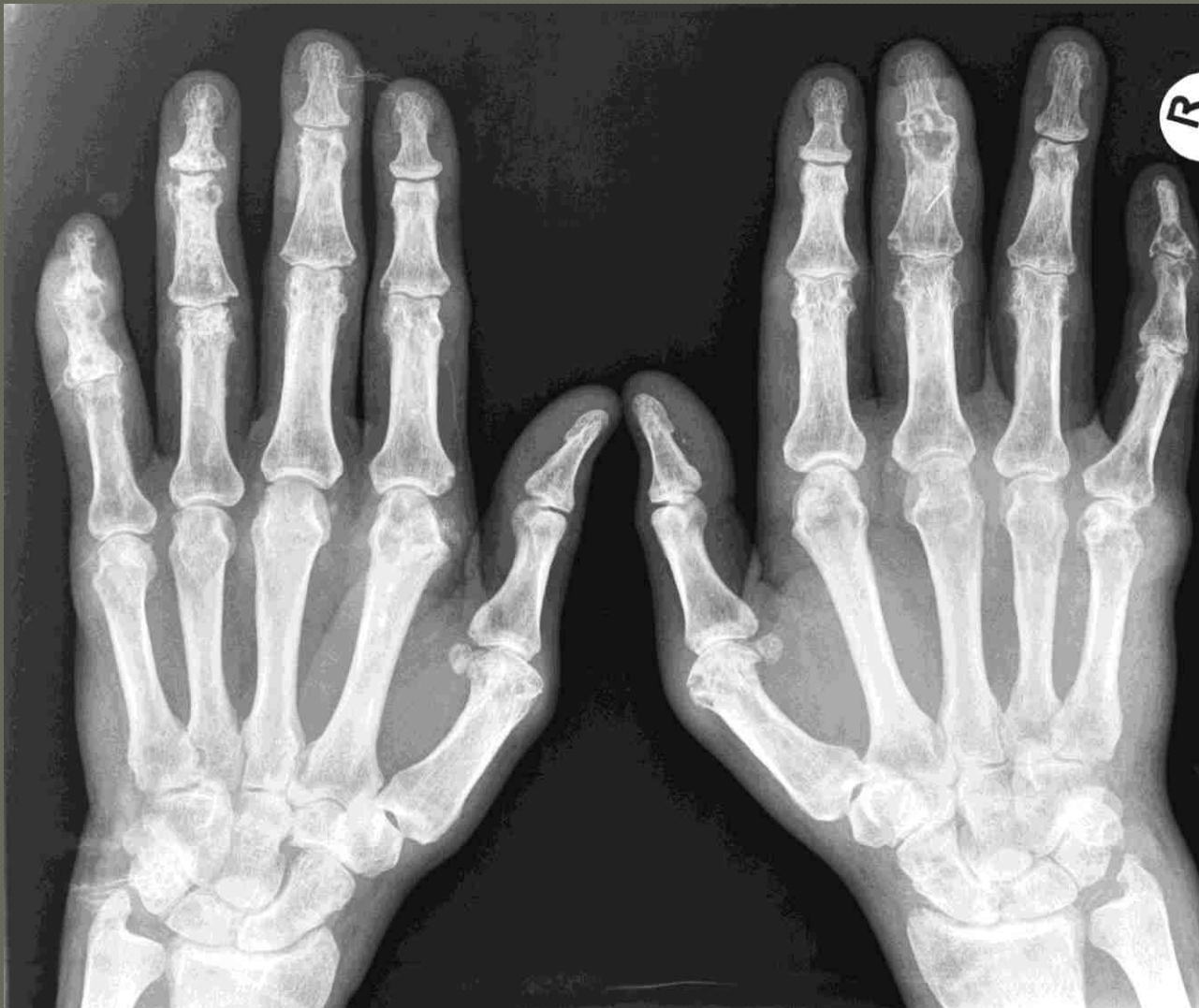

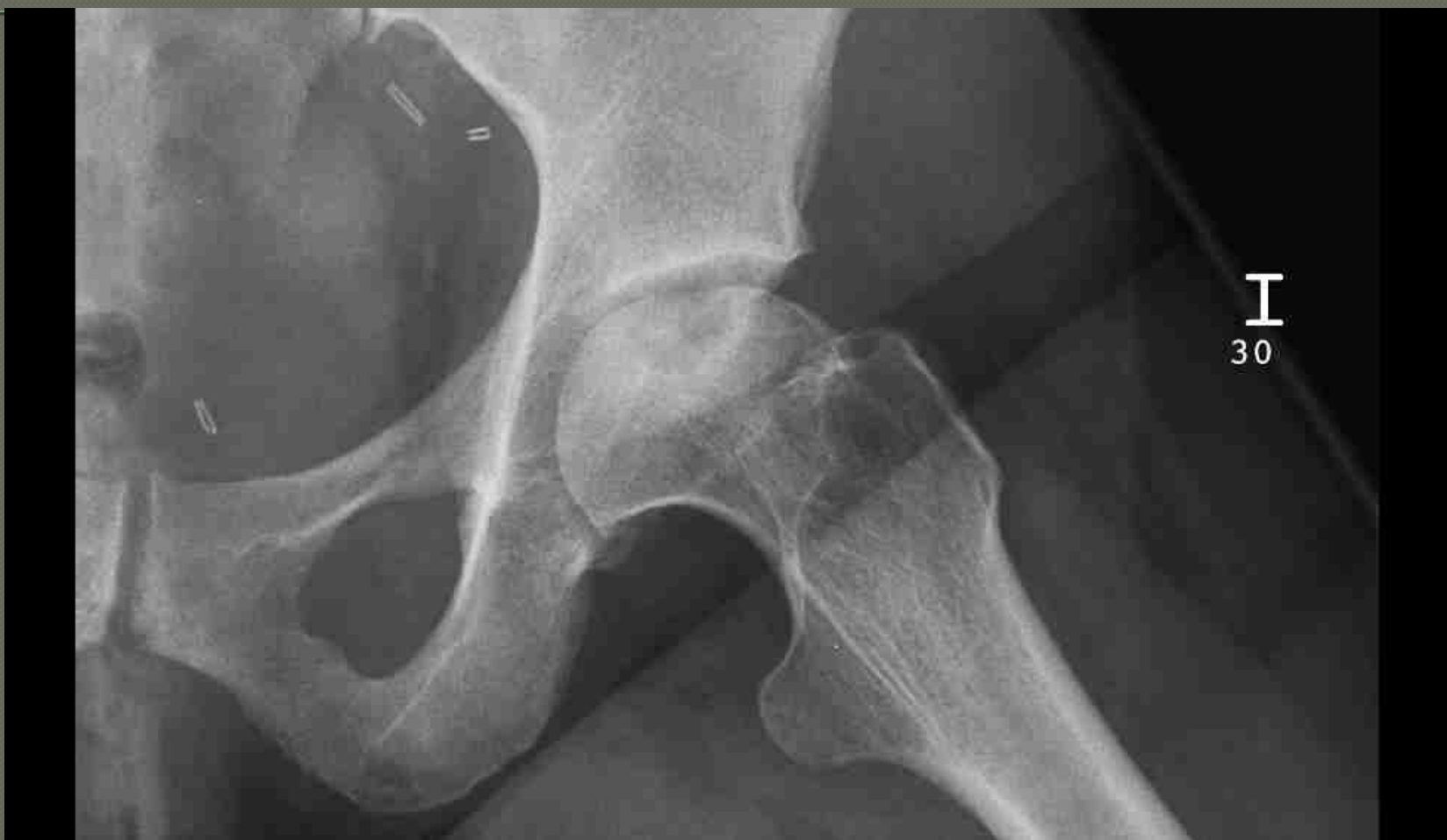

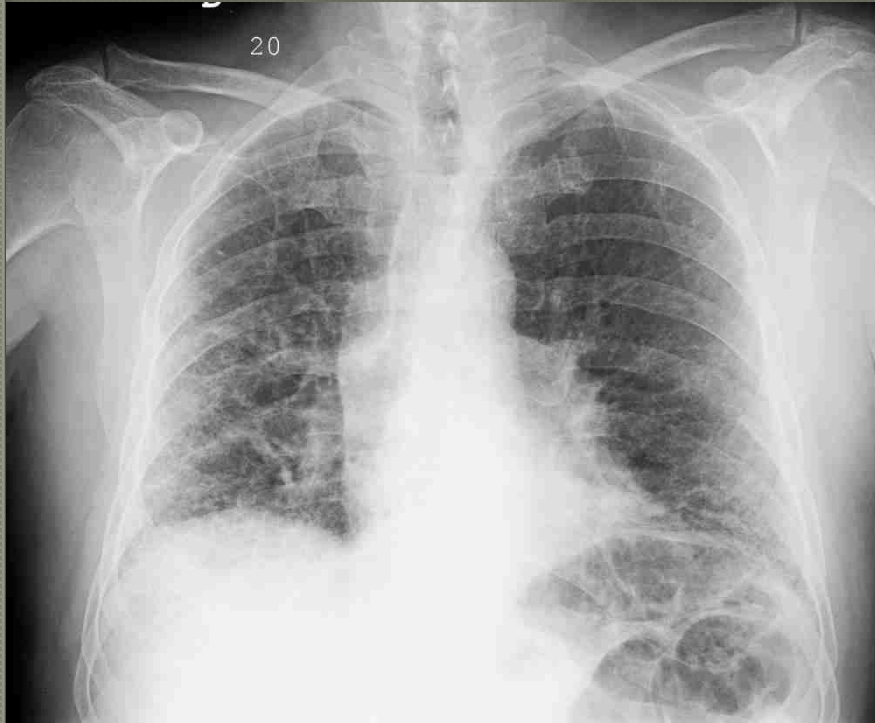

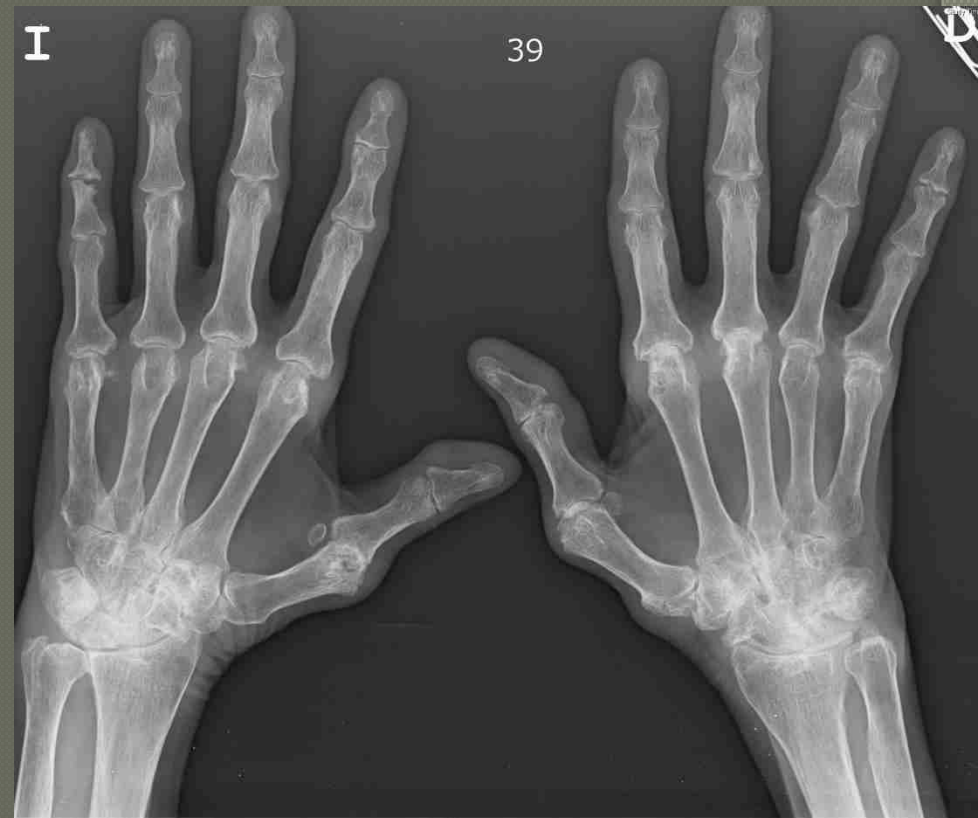

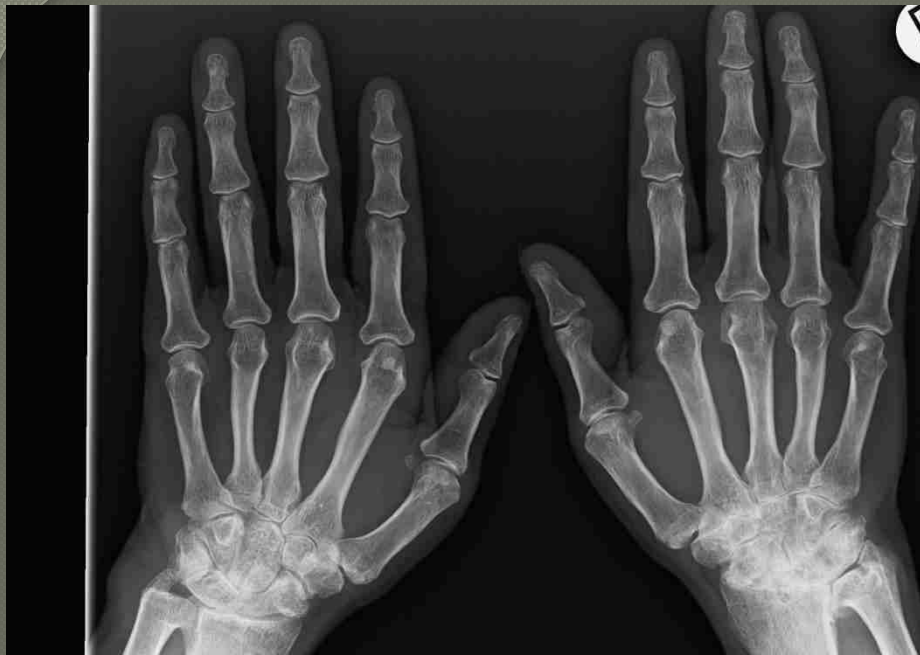

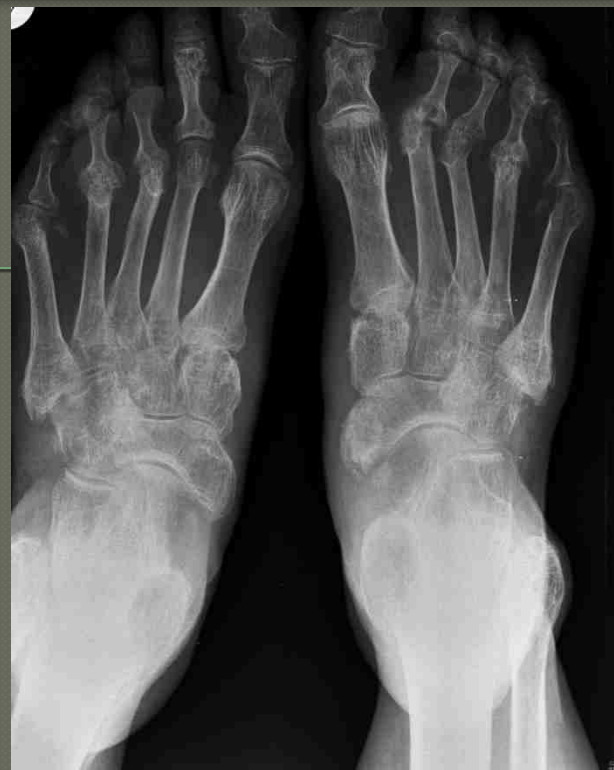

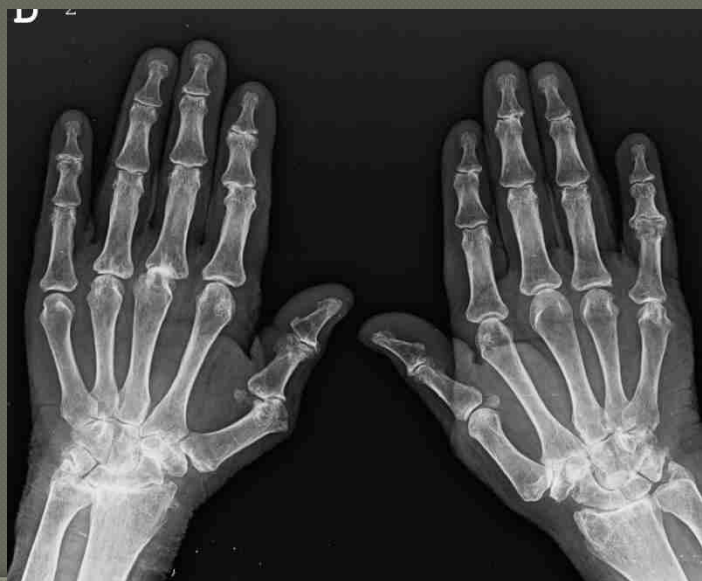

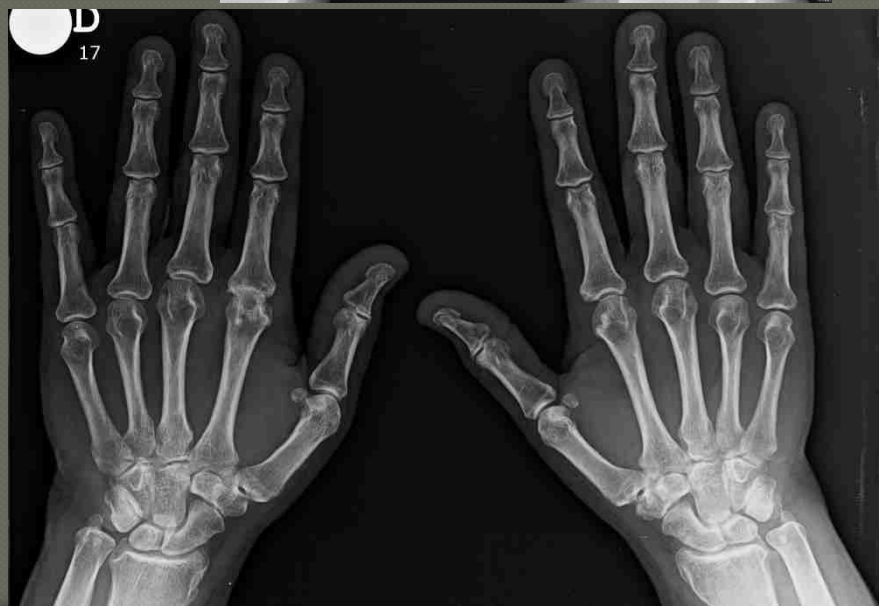

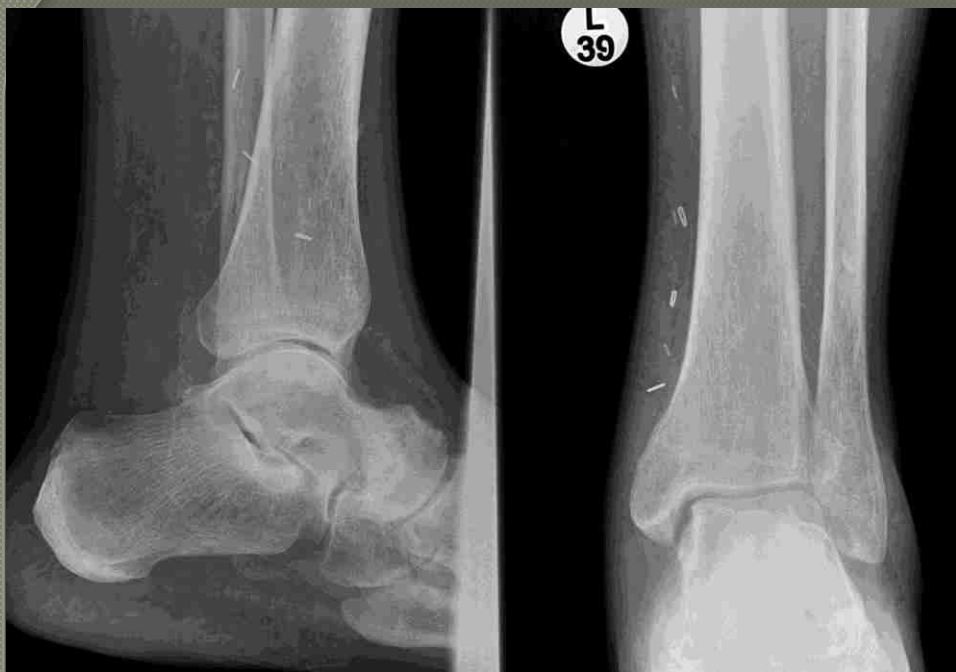

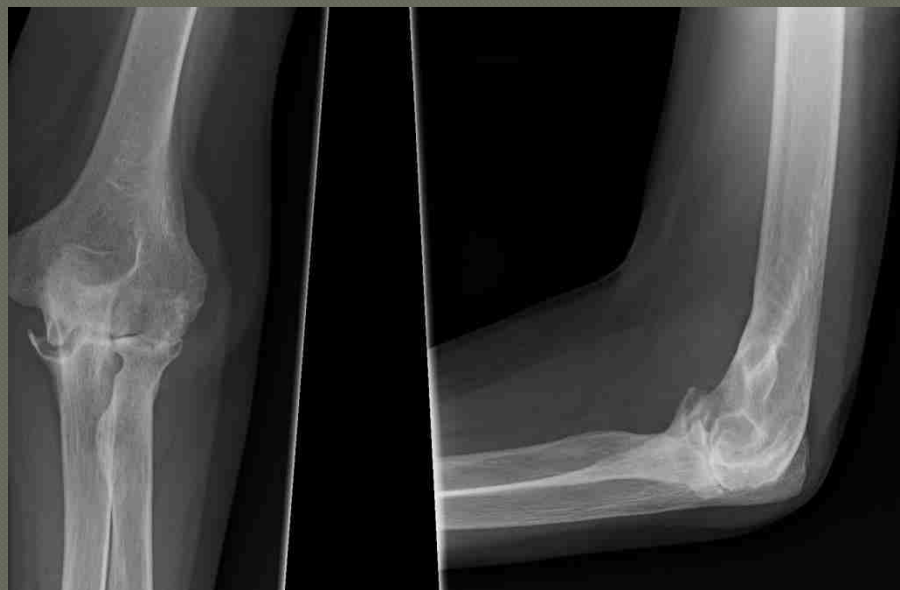

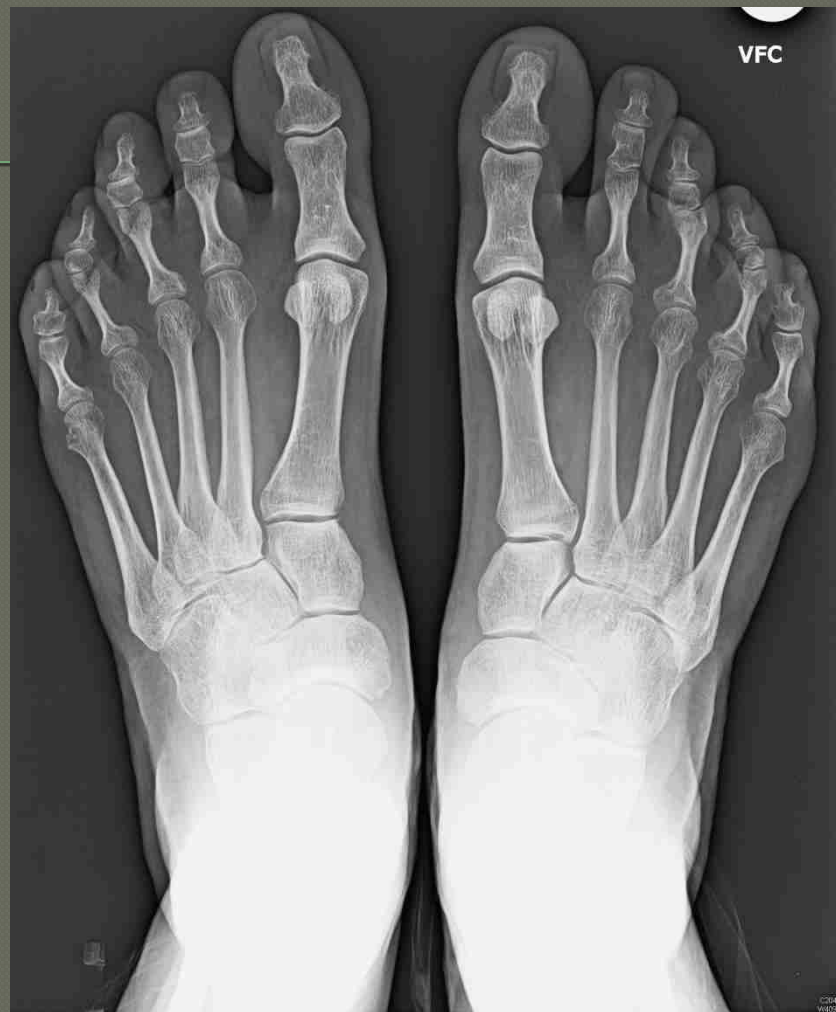

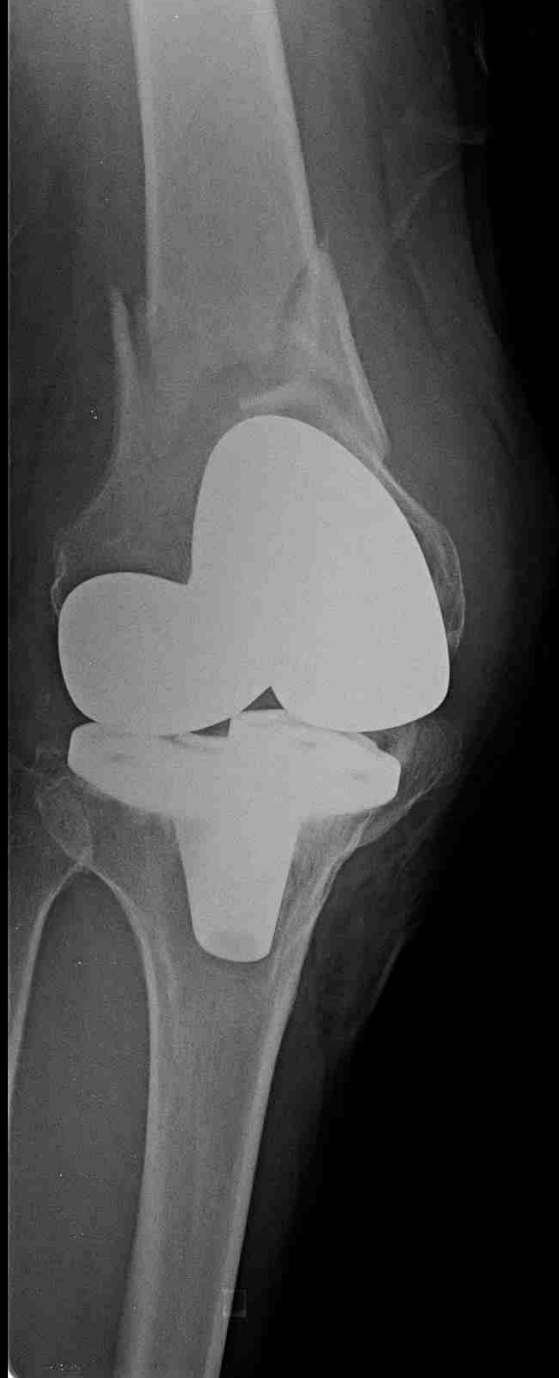

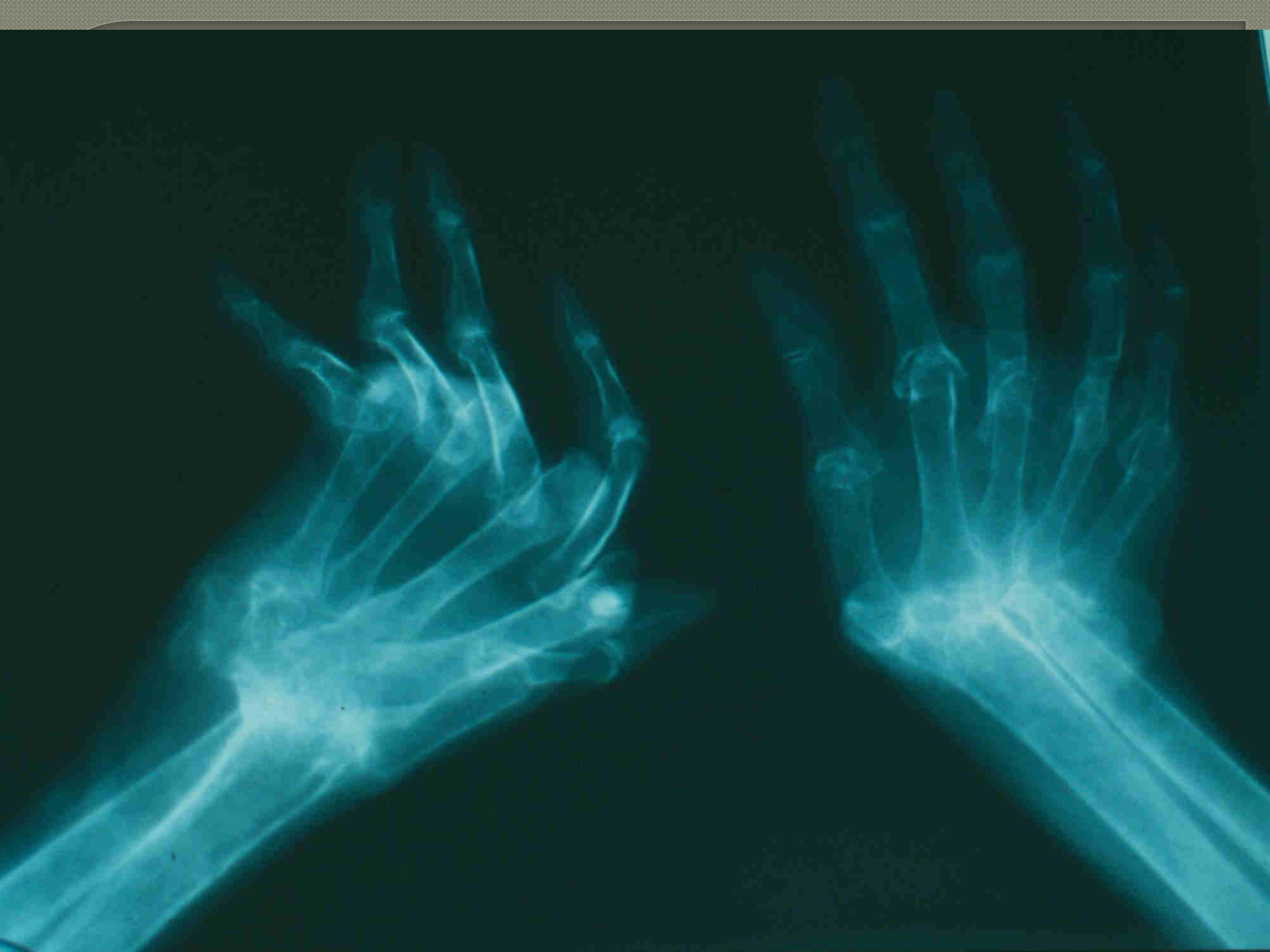

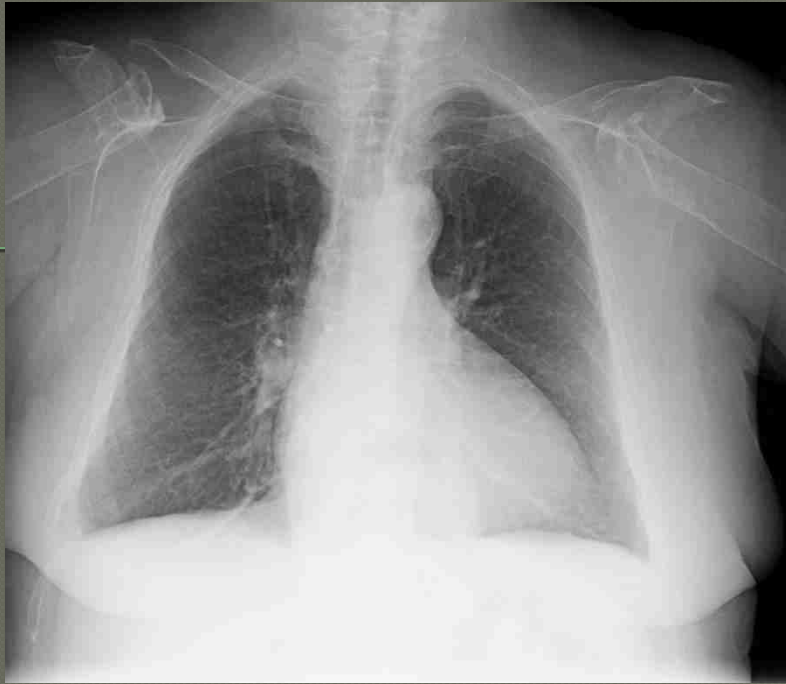

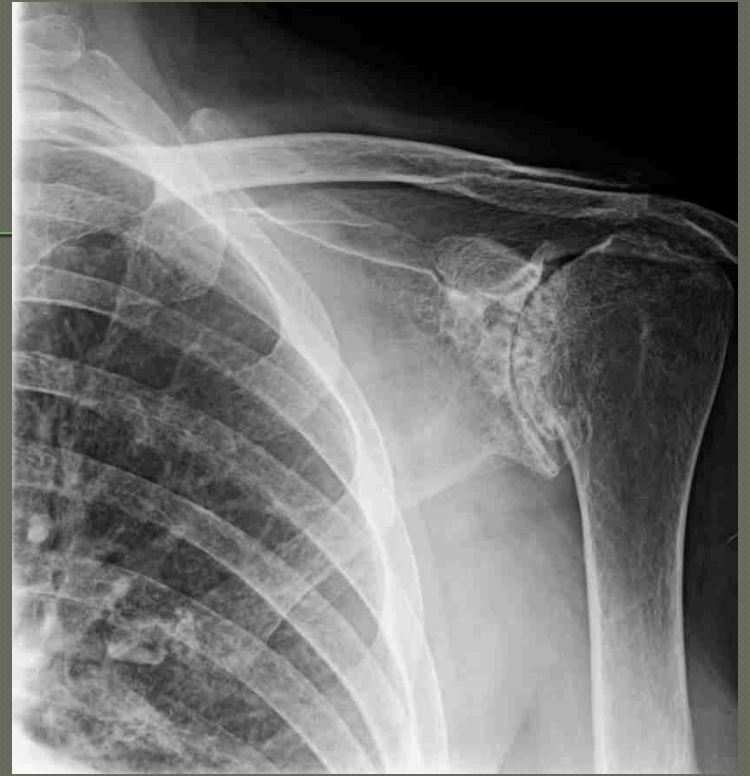

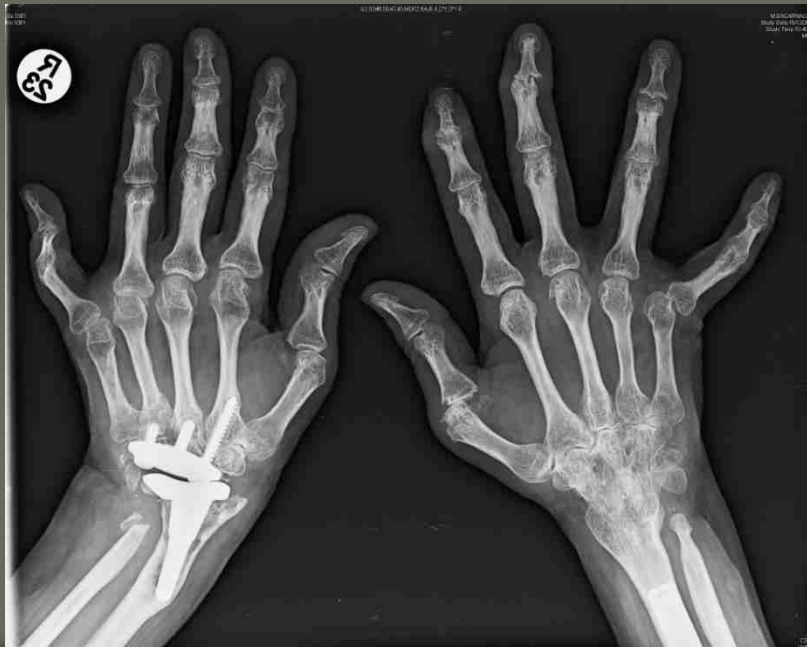

10



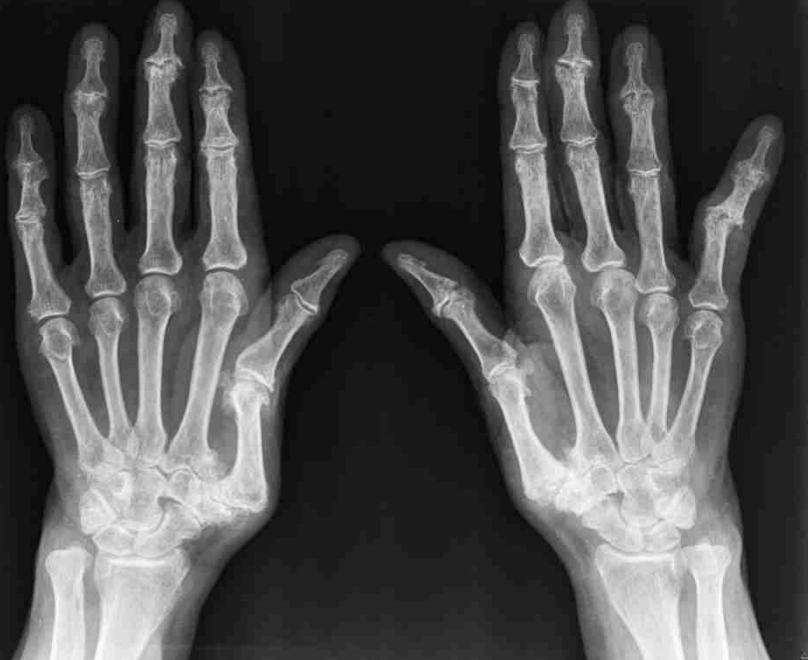

41



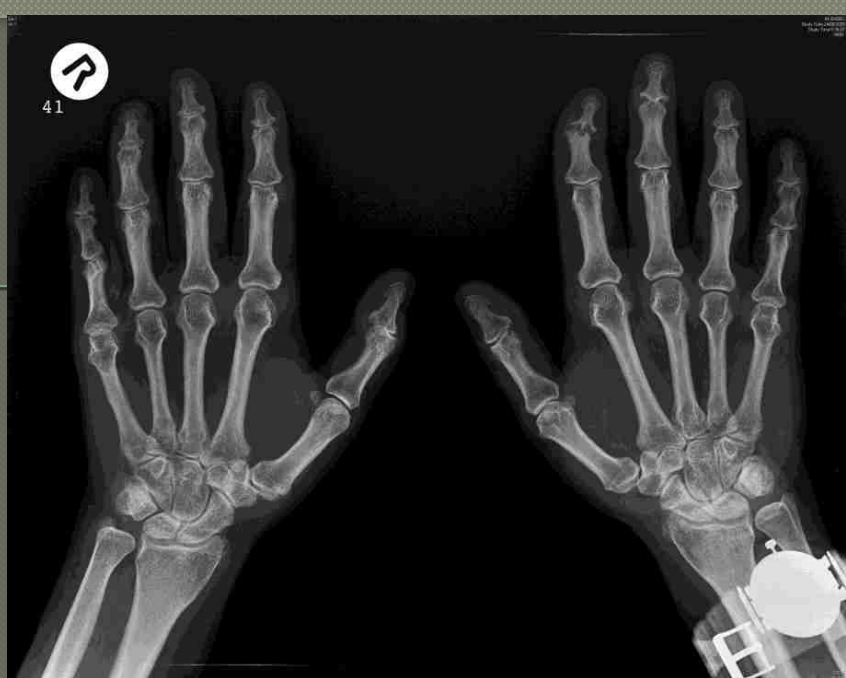

44



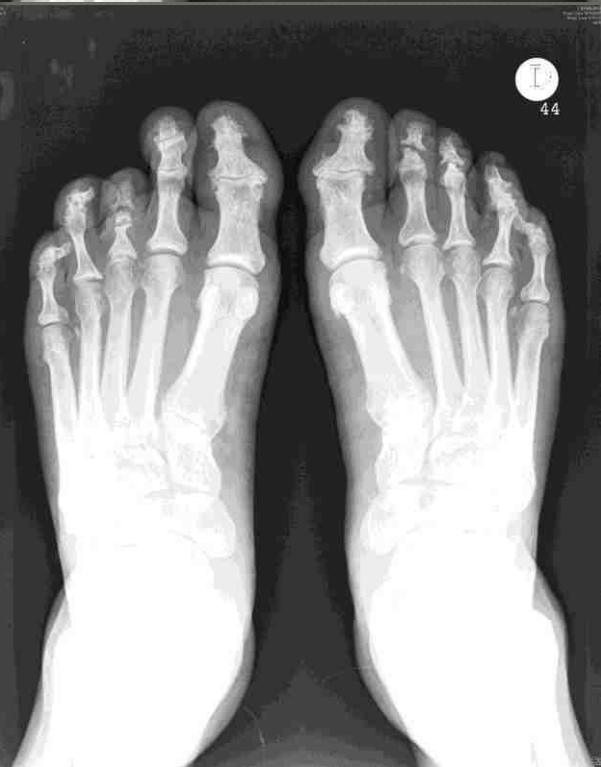

41



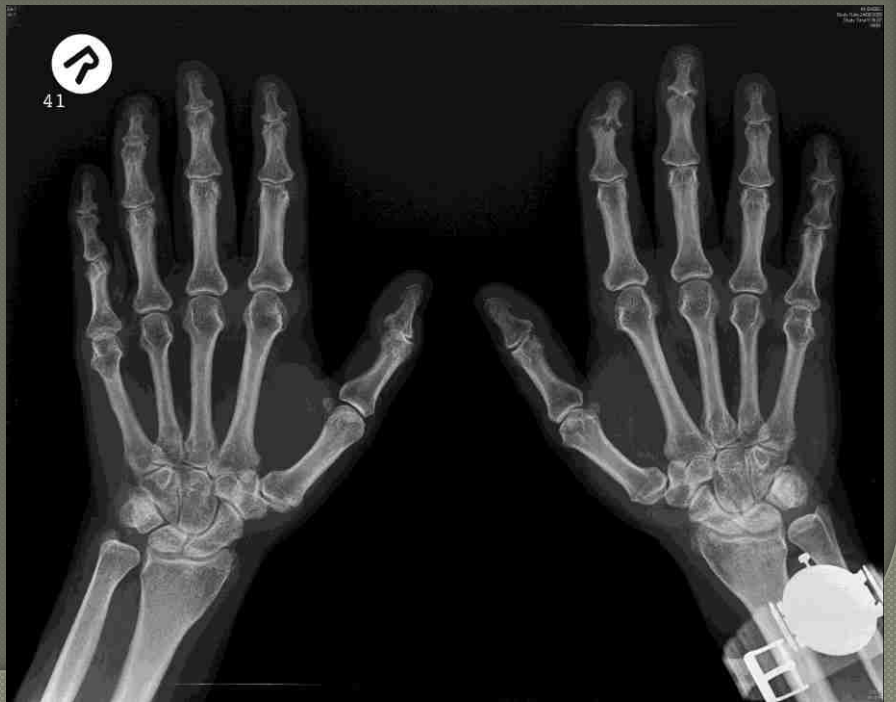

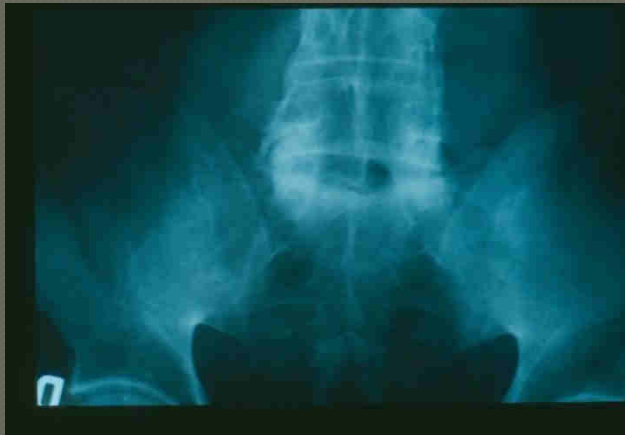

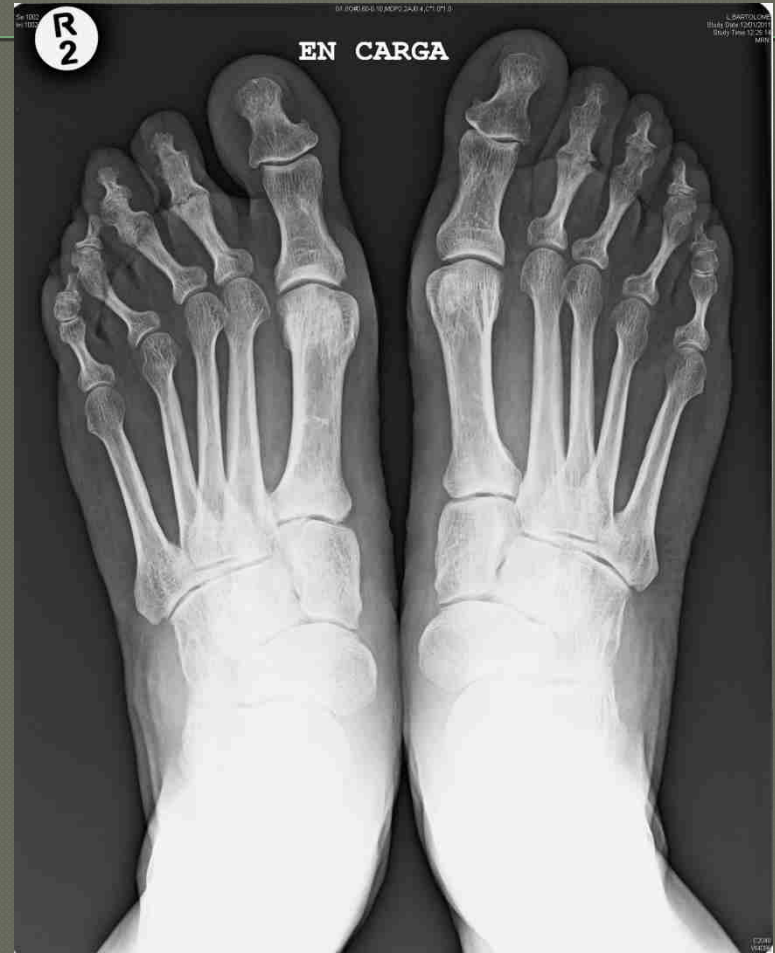

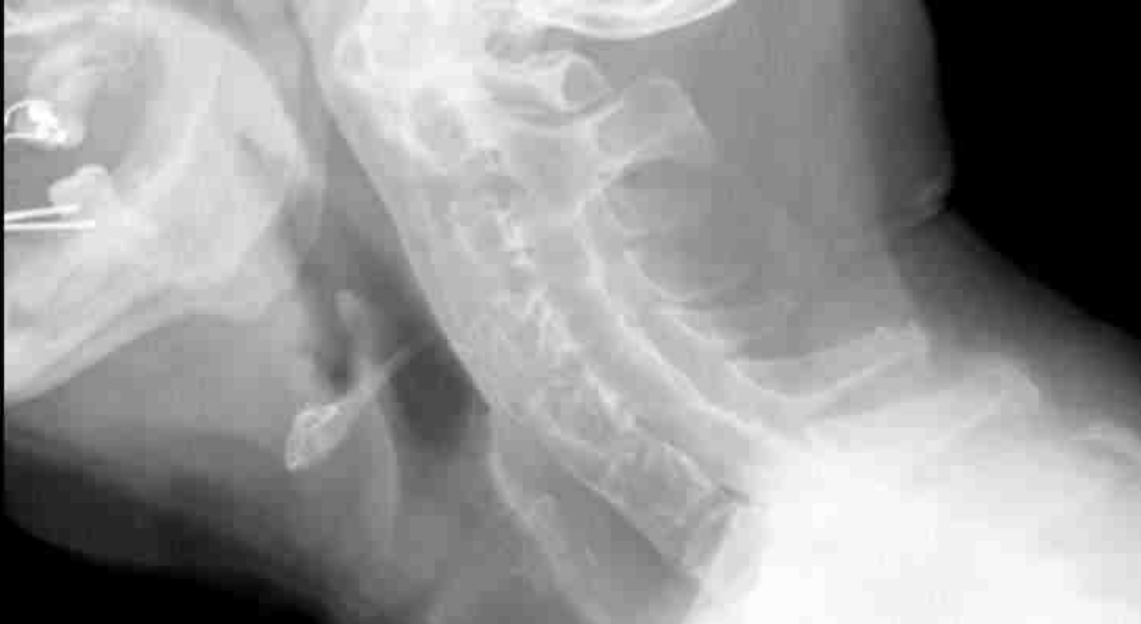

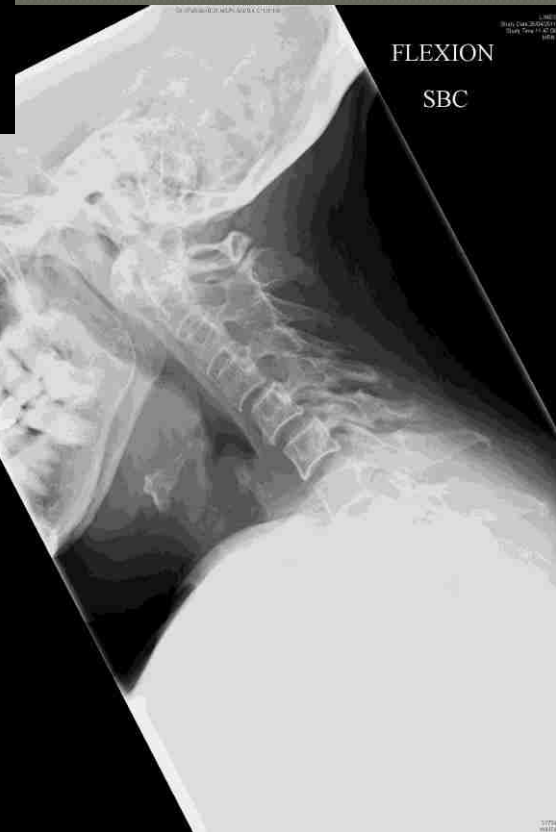

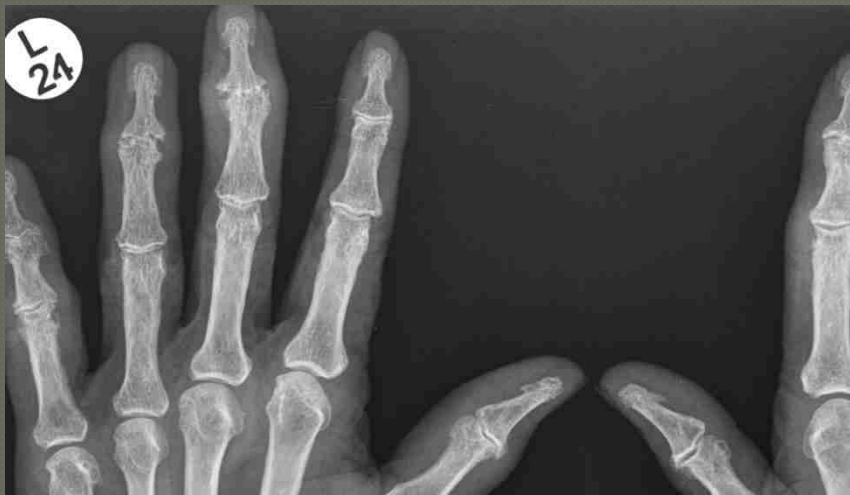

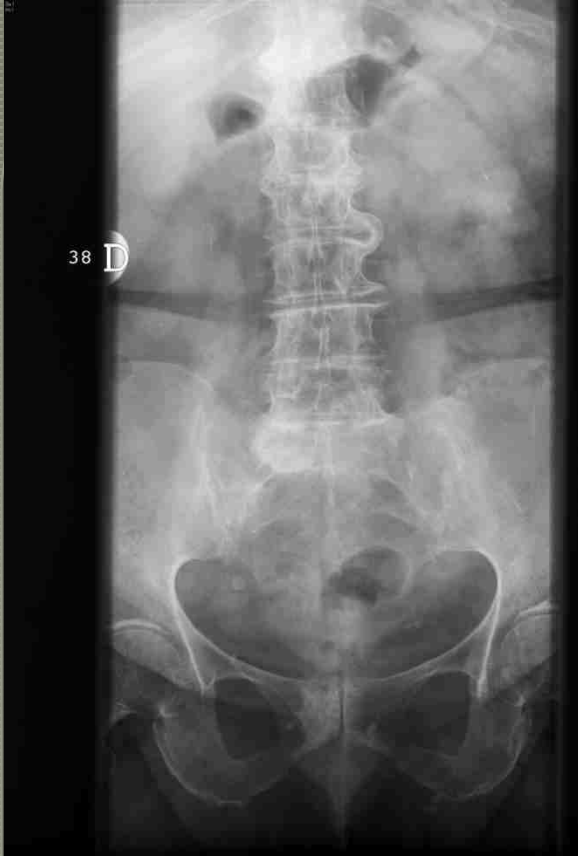

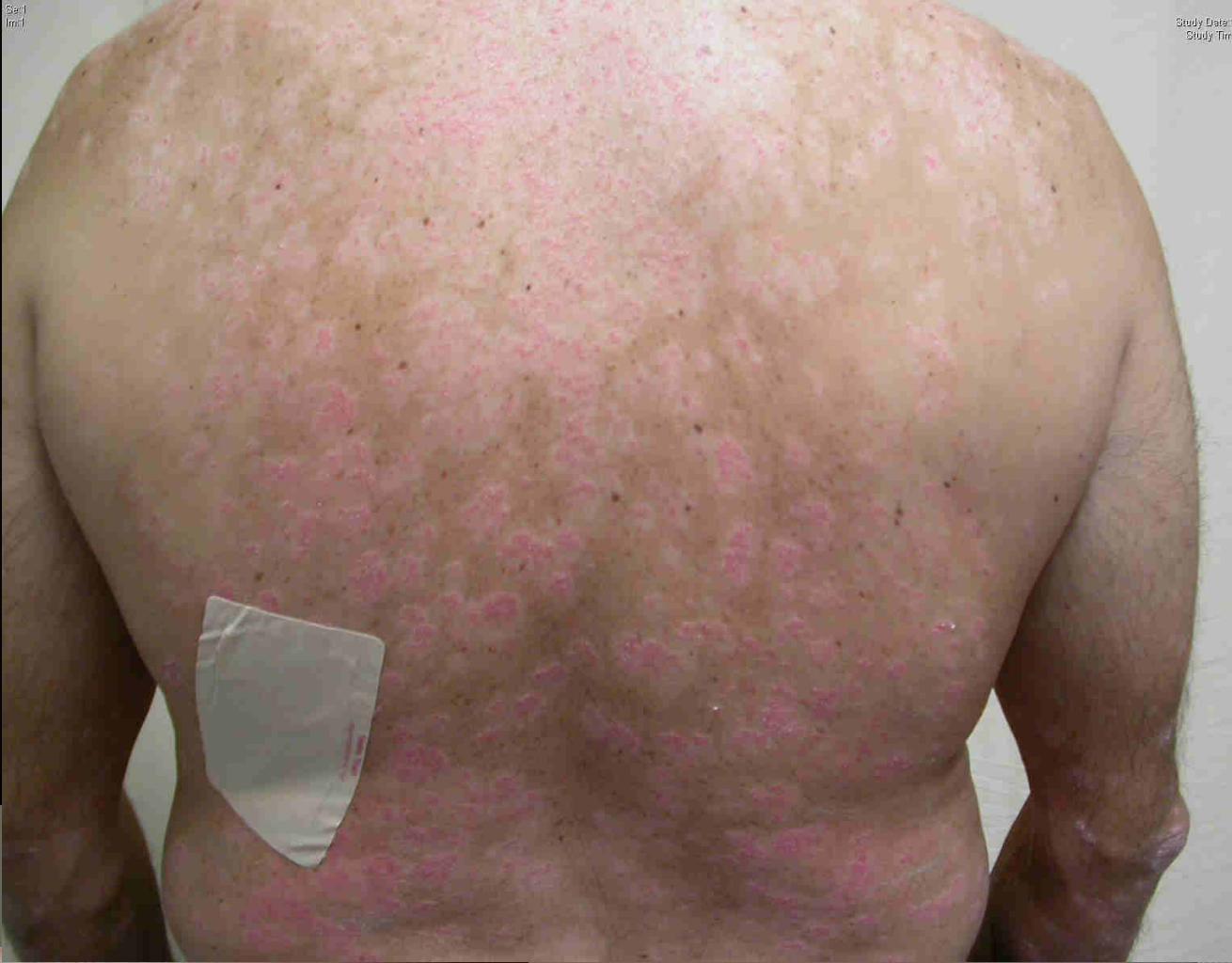

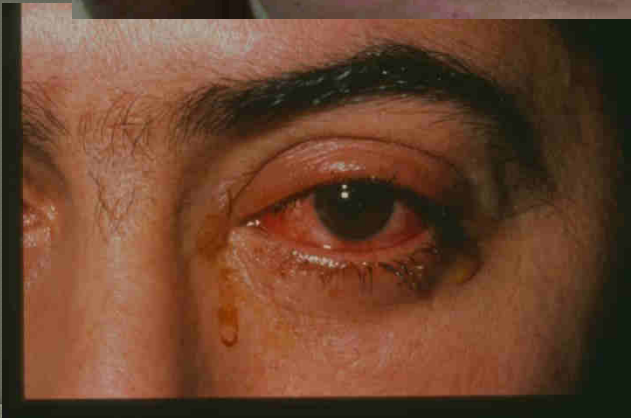

2
IPE

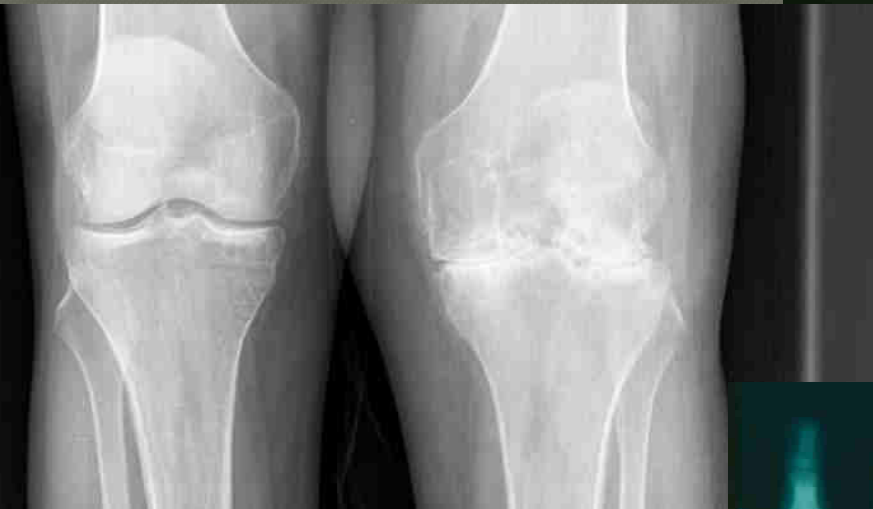

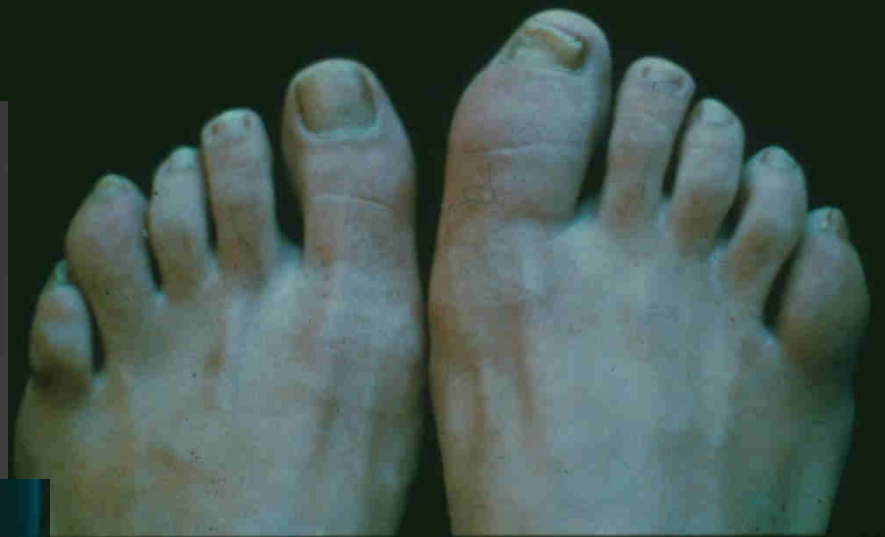

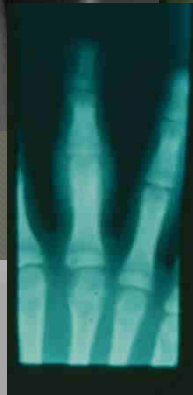

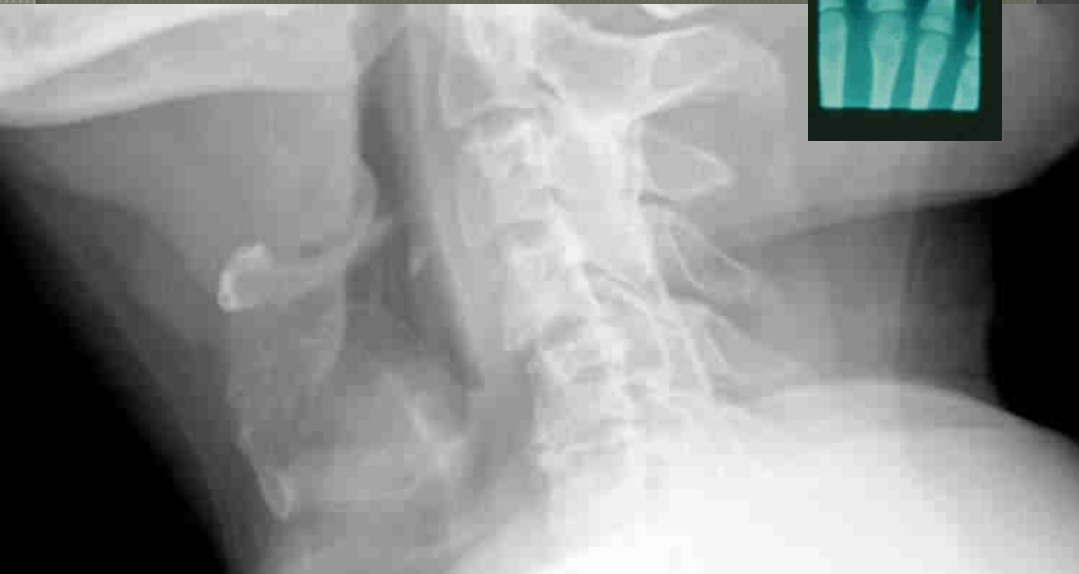

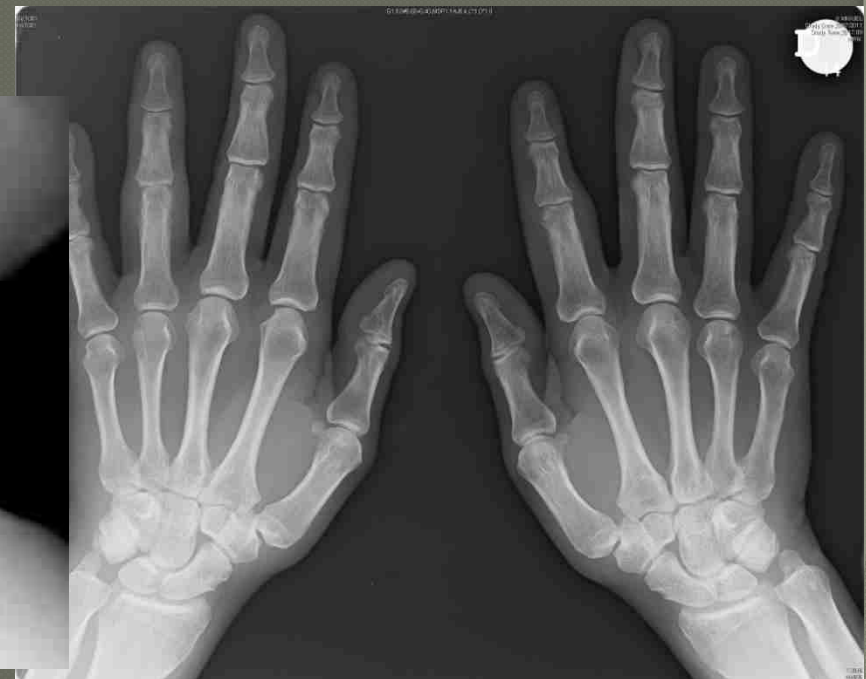

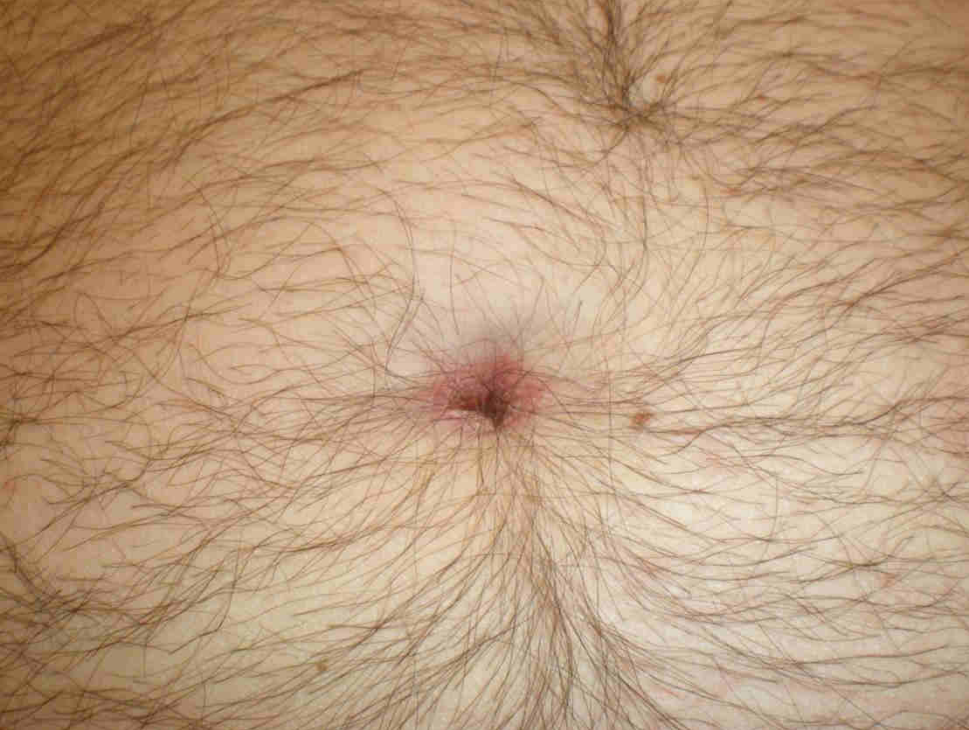

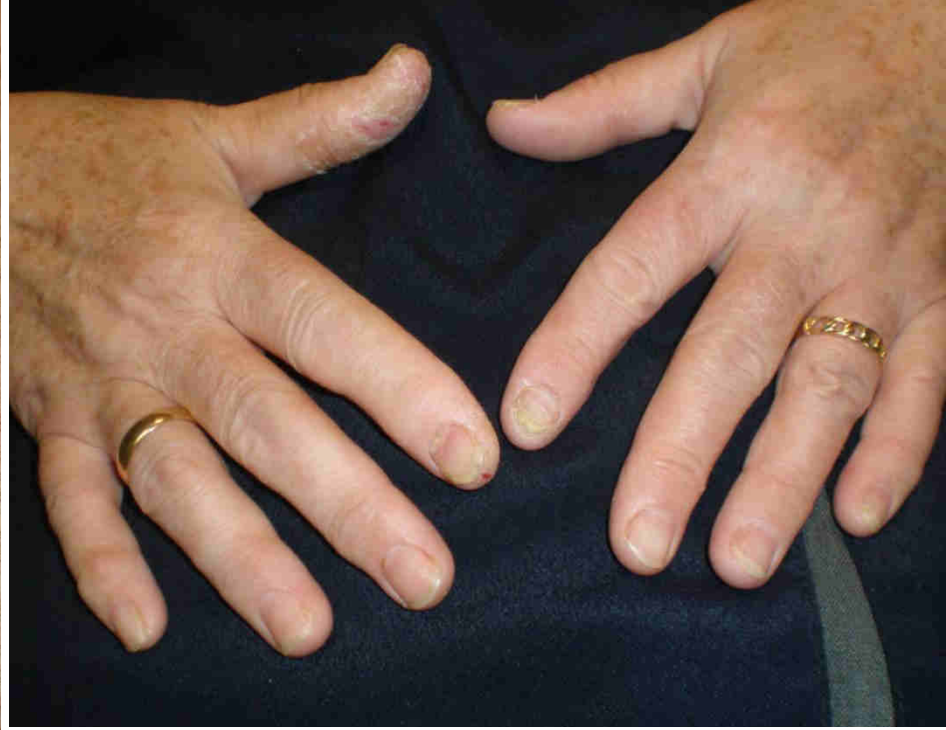

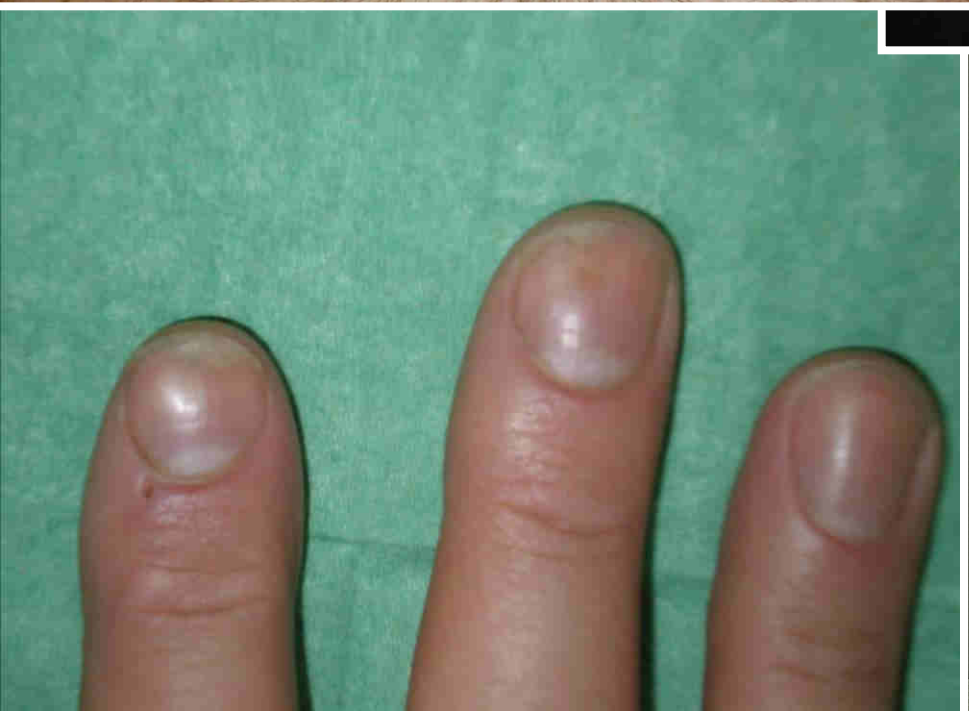

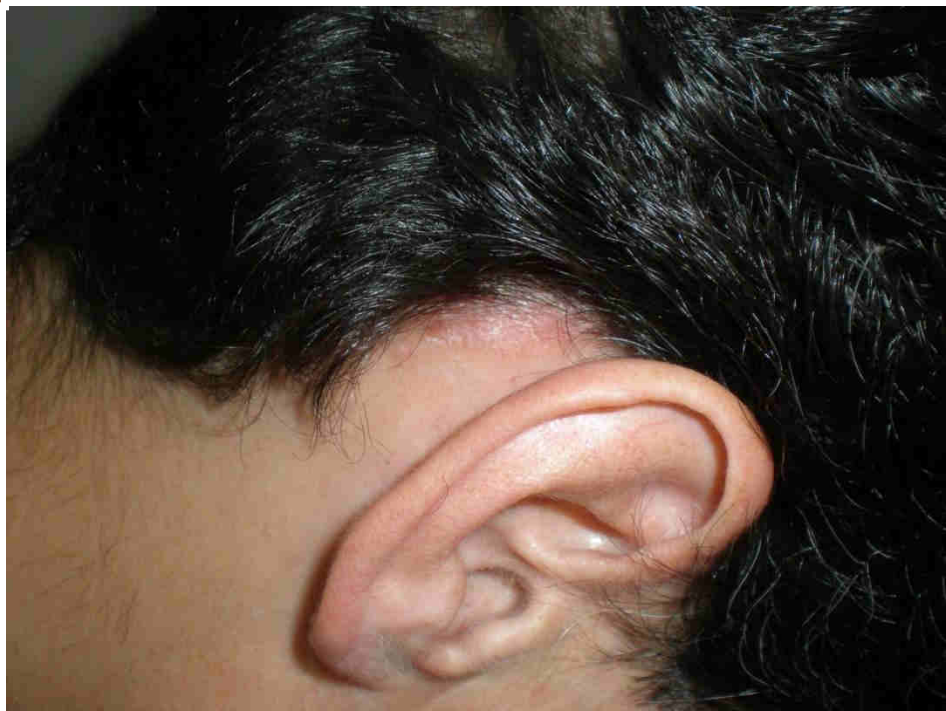

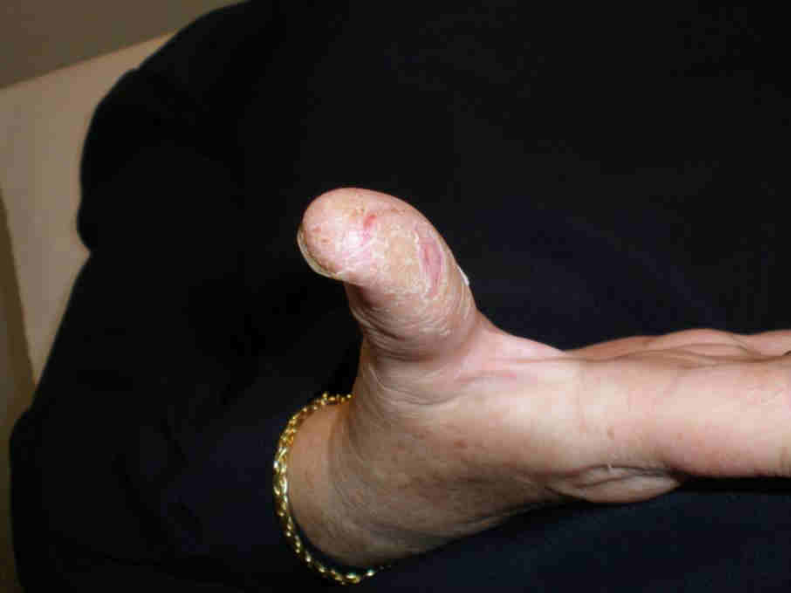

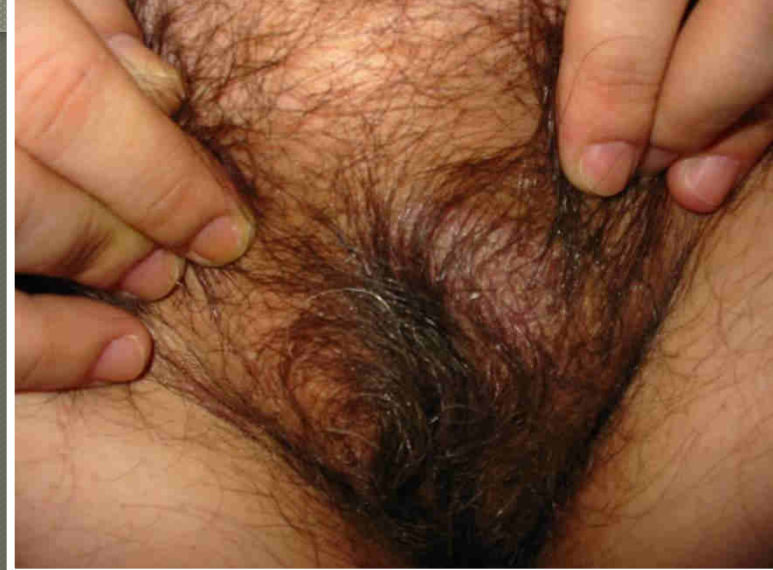

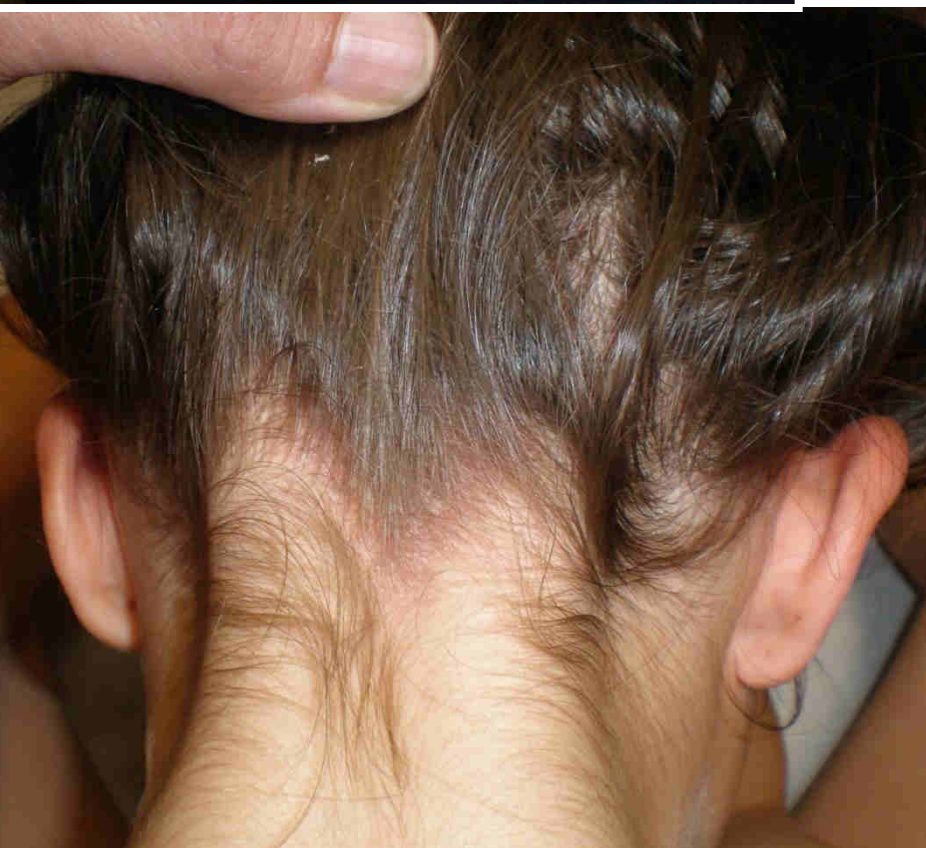

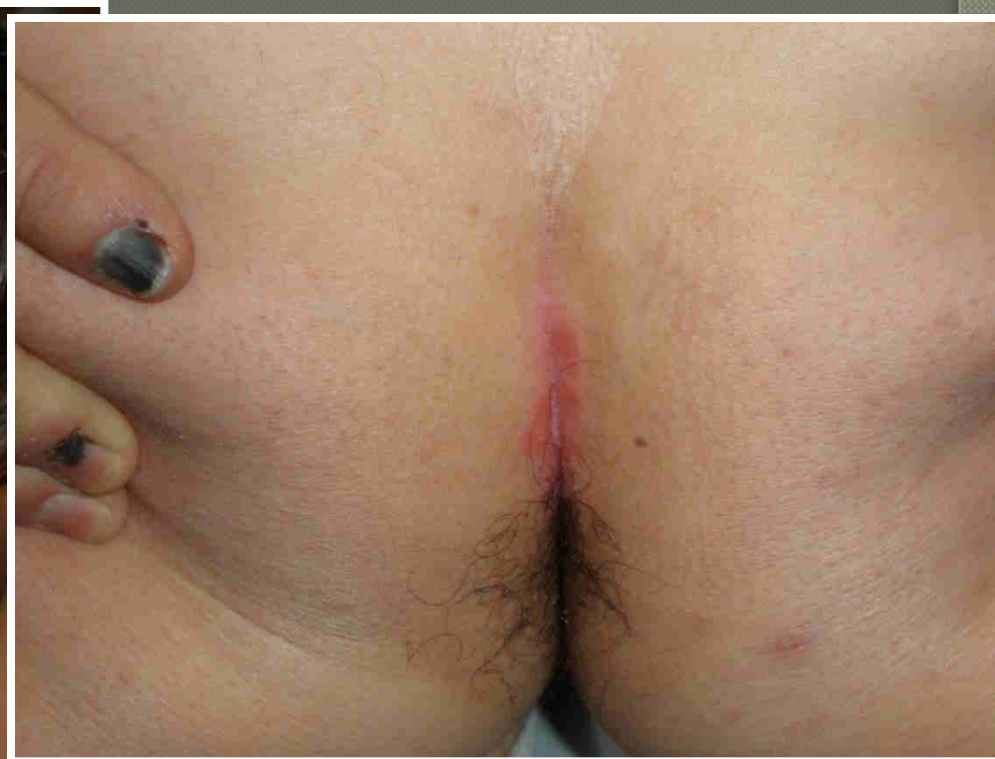

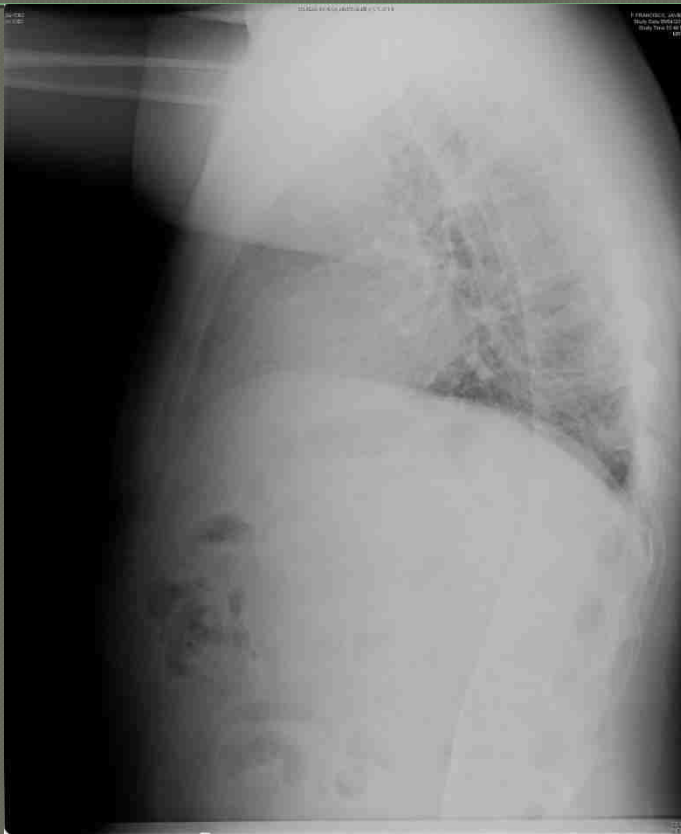

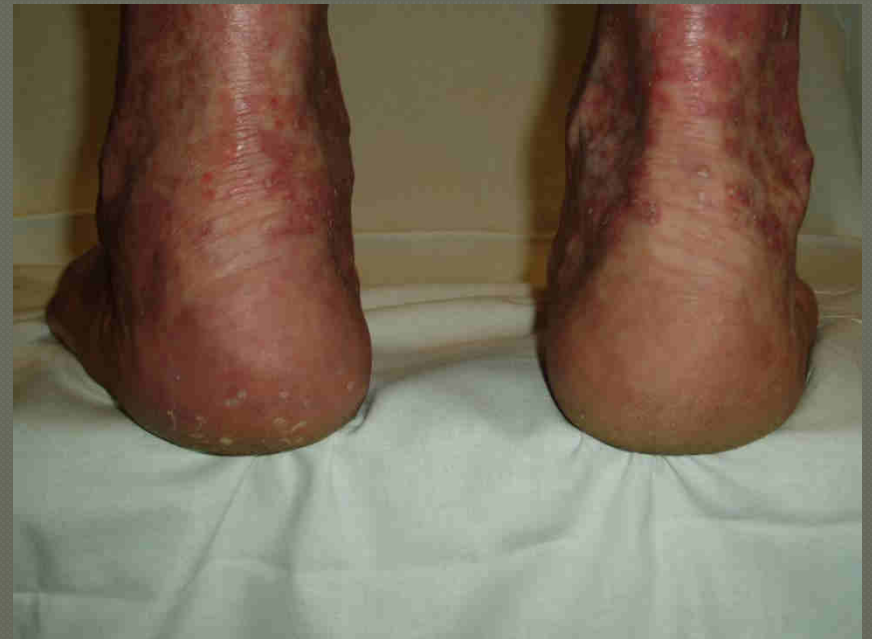

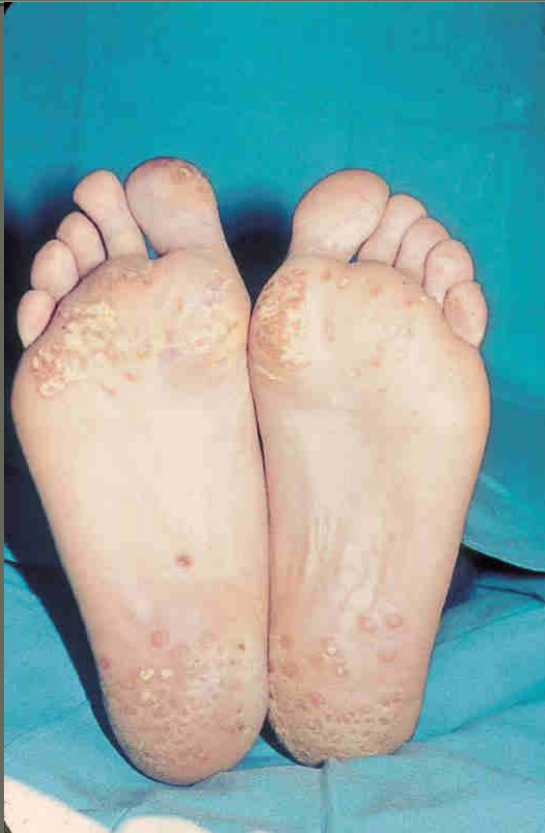

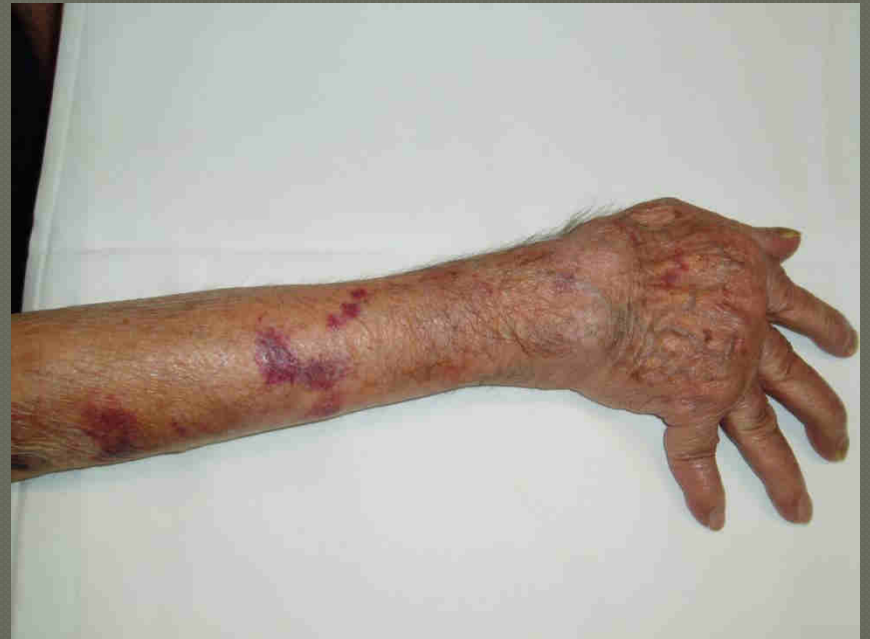

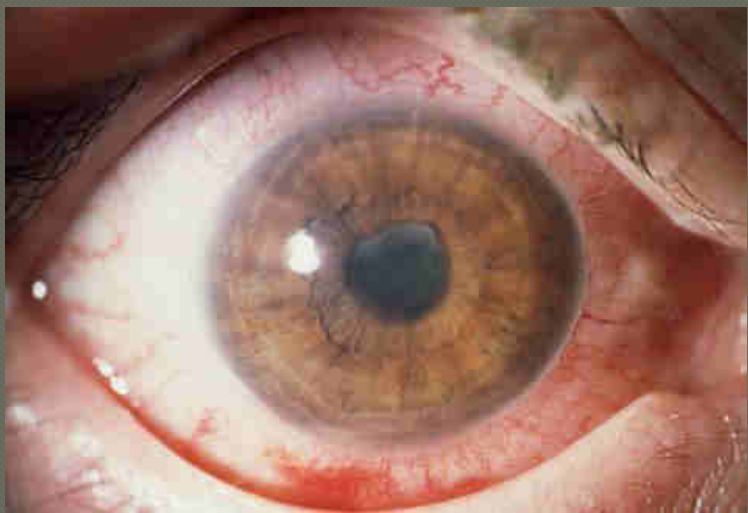

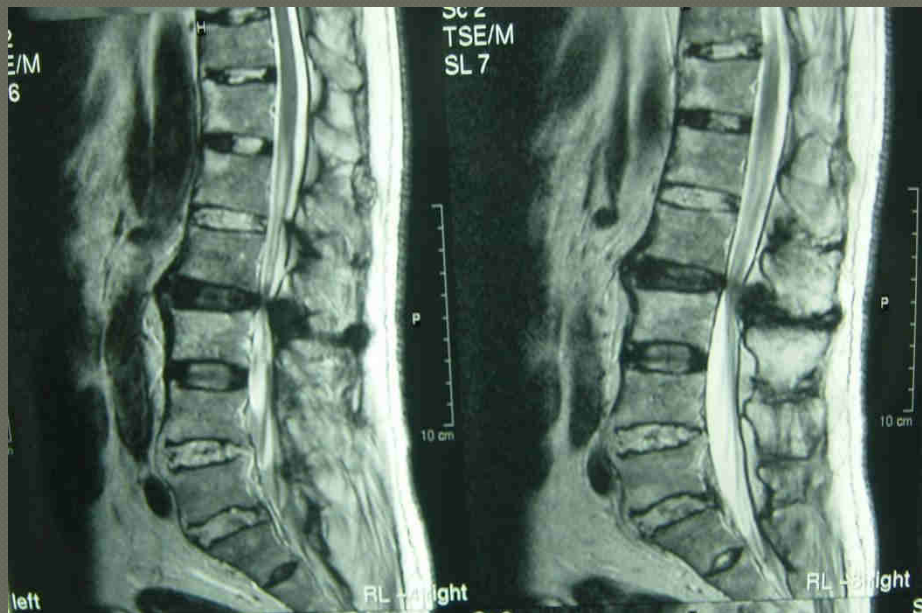

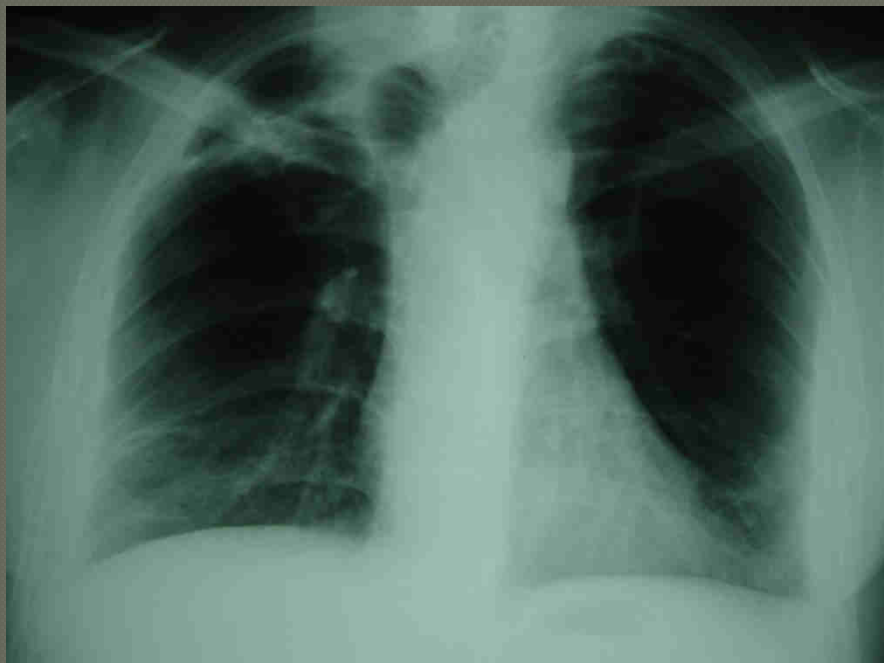

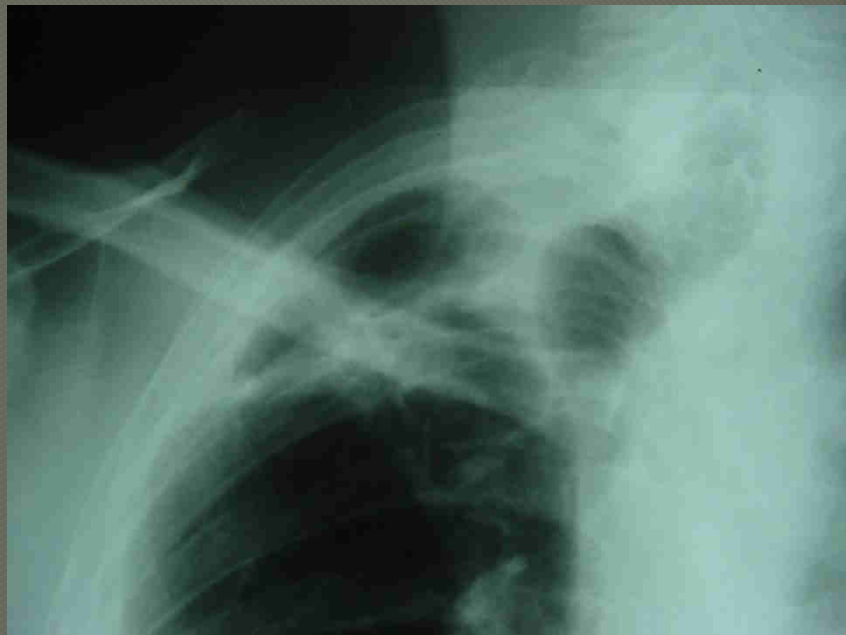

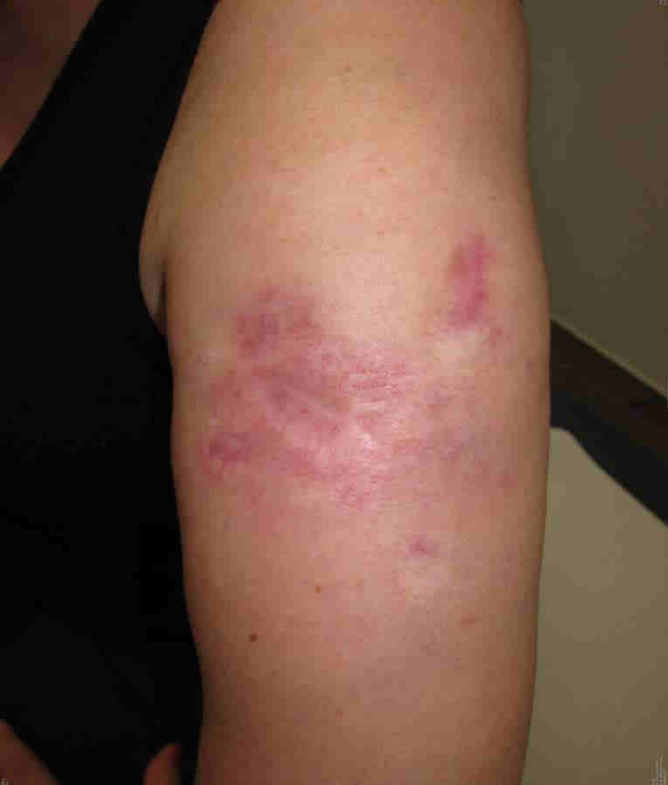

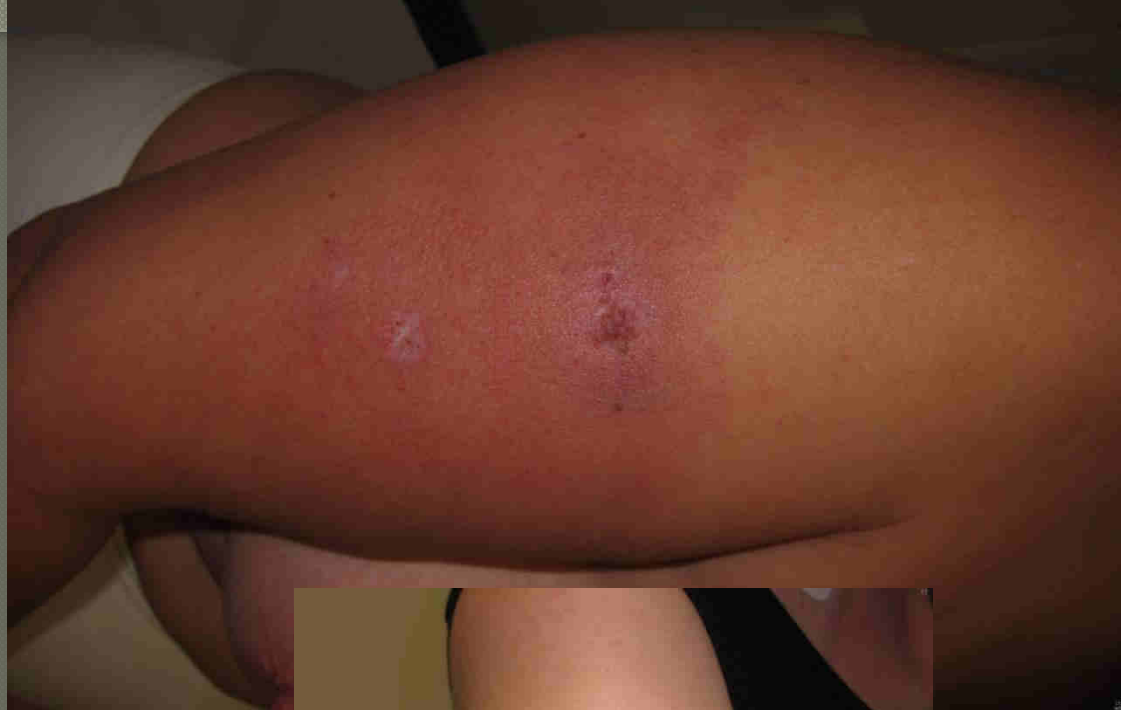

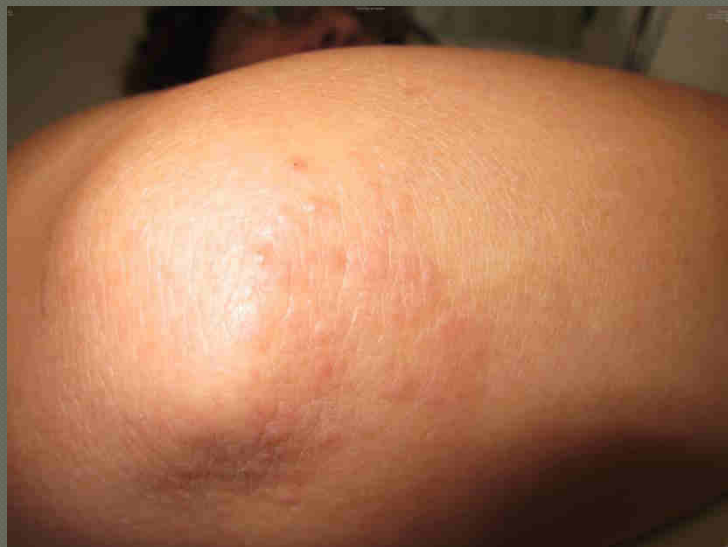

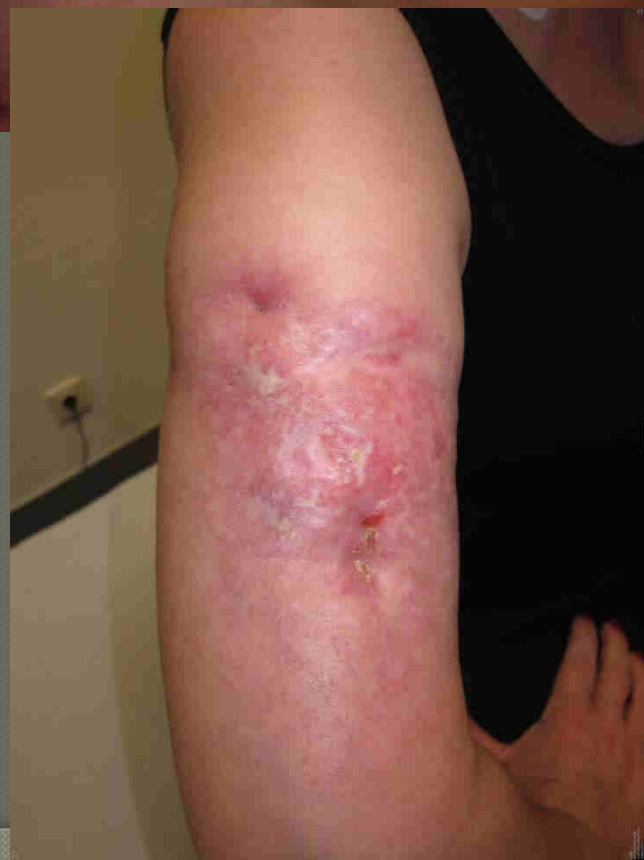

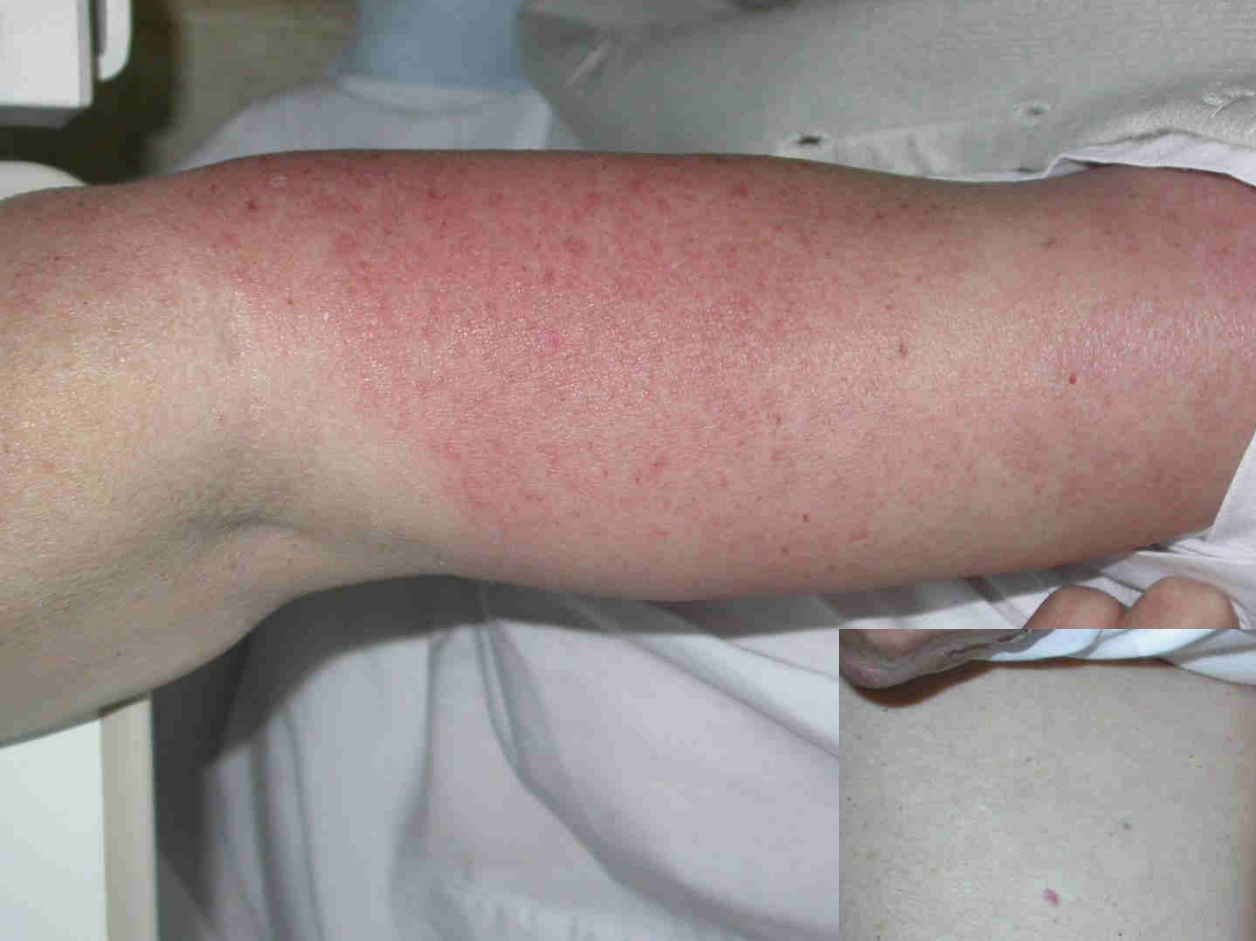

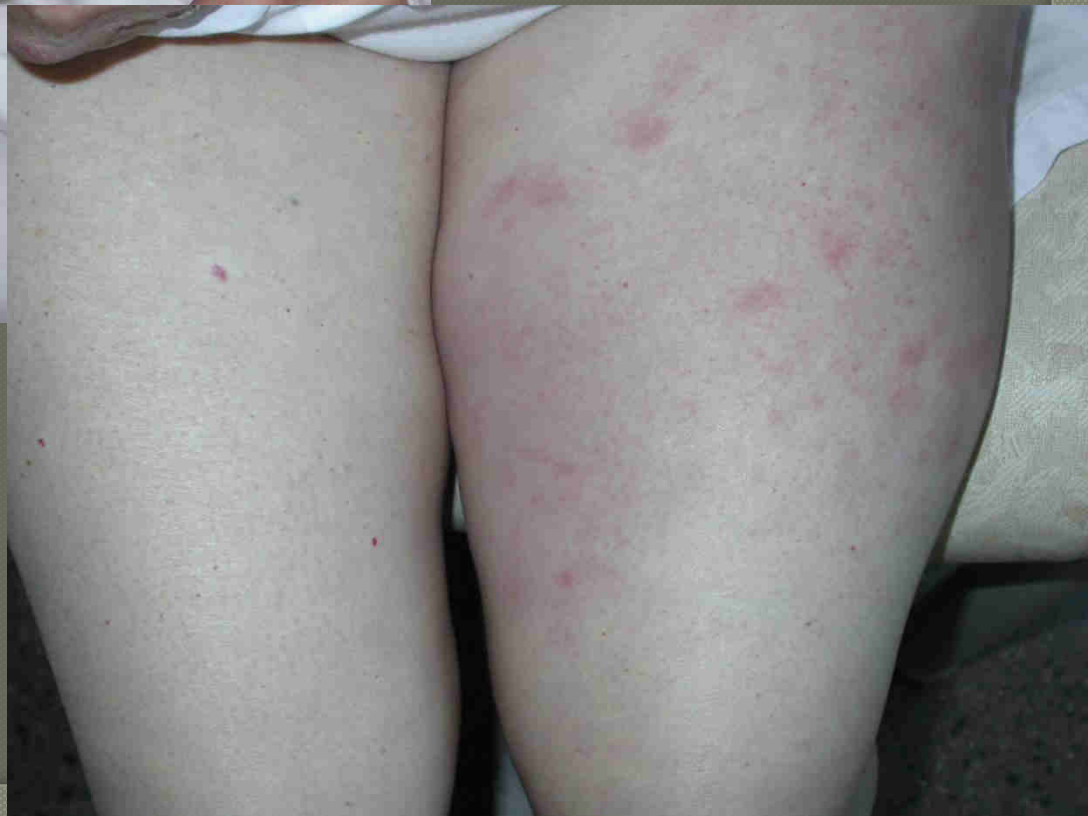

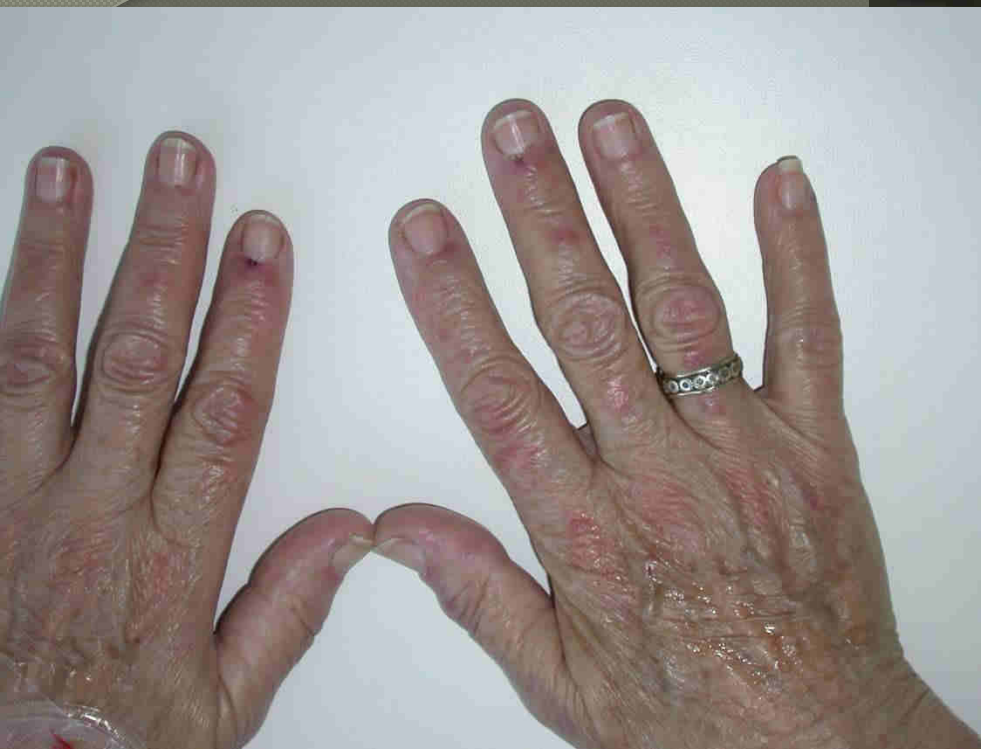

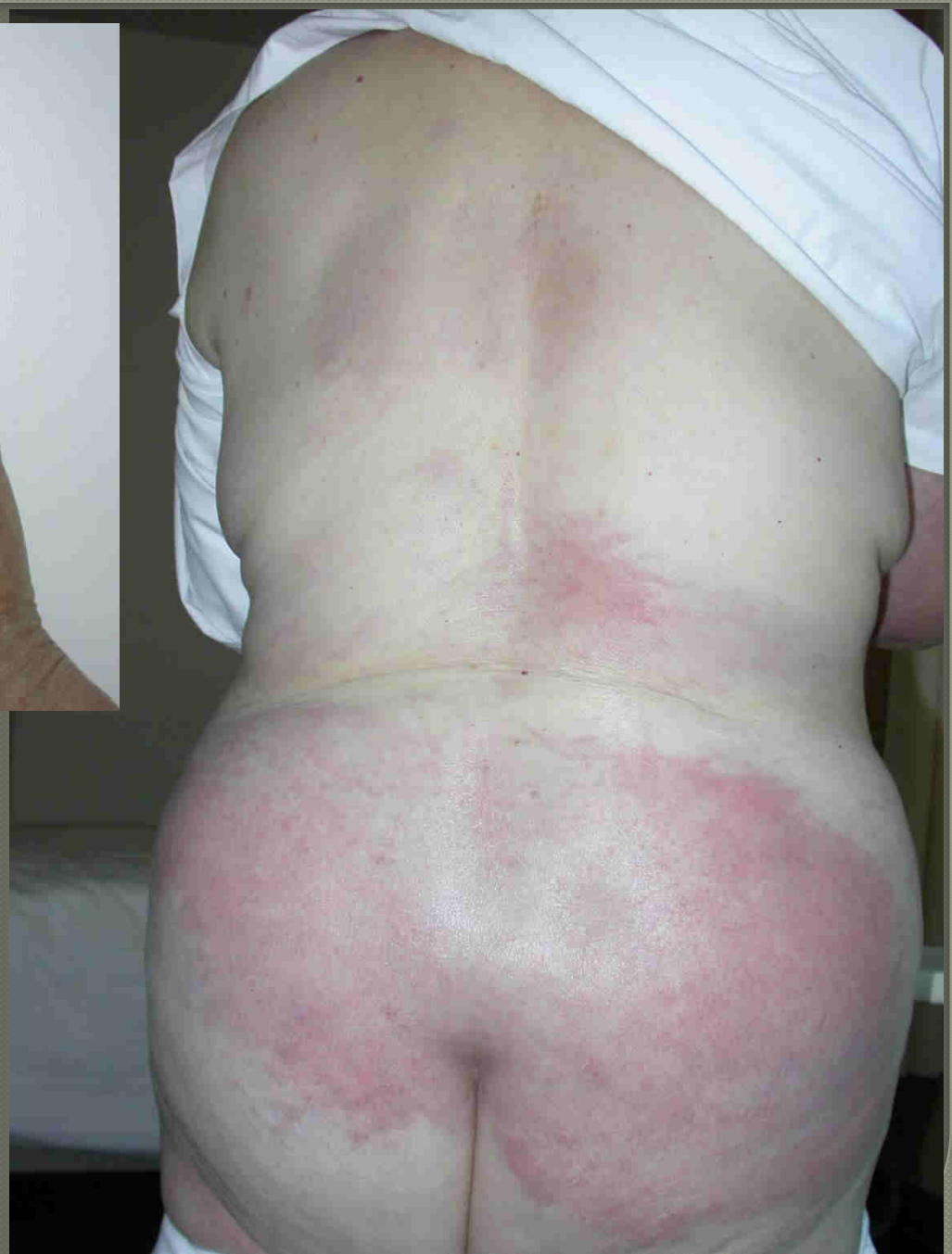

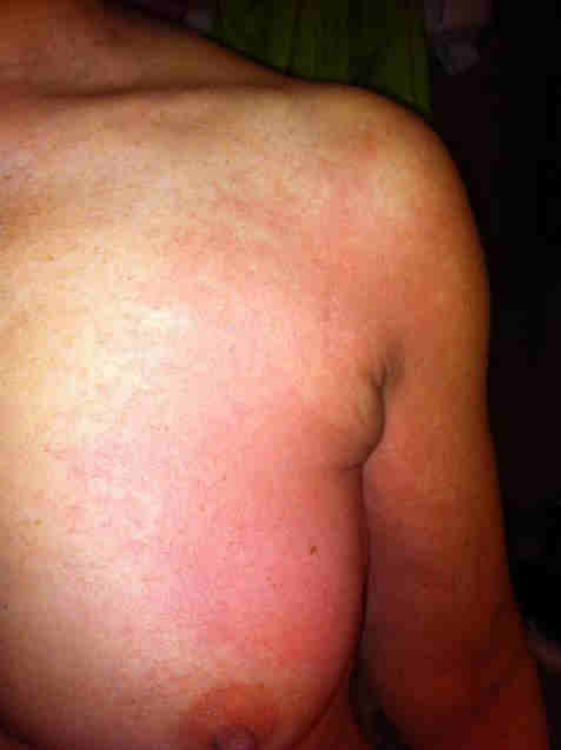

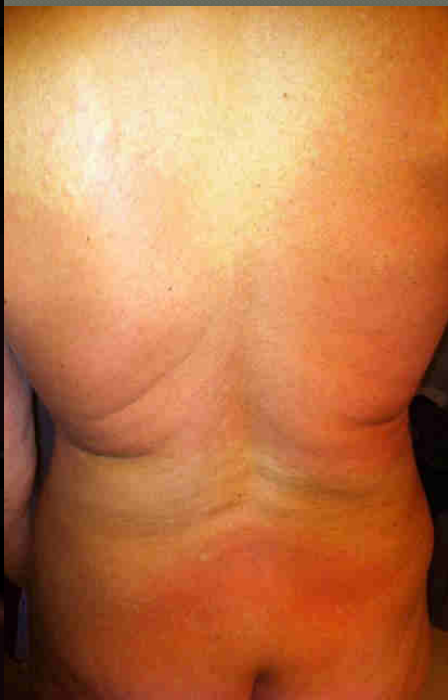

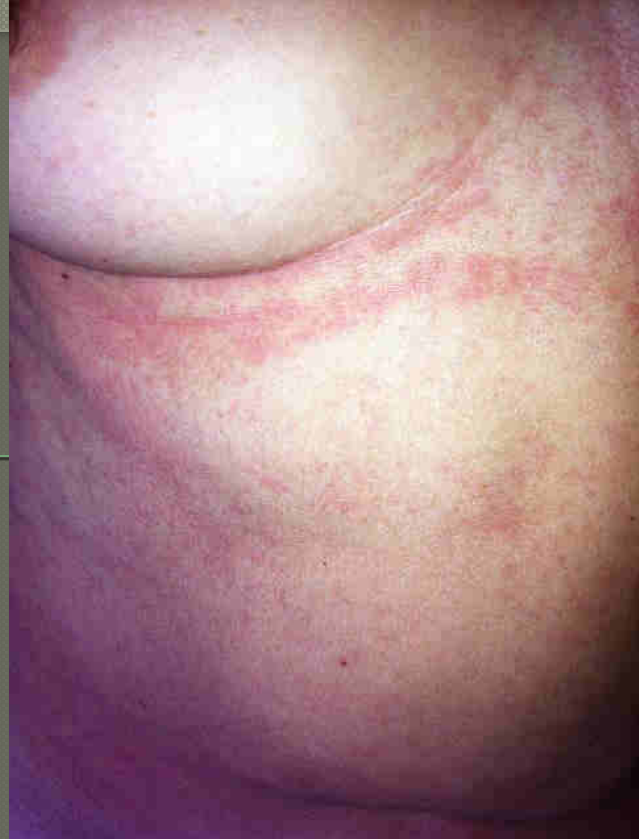

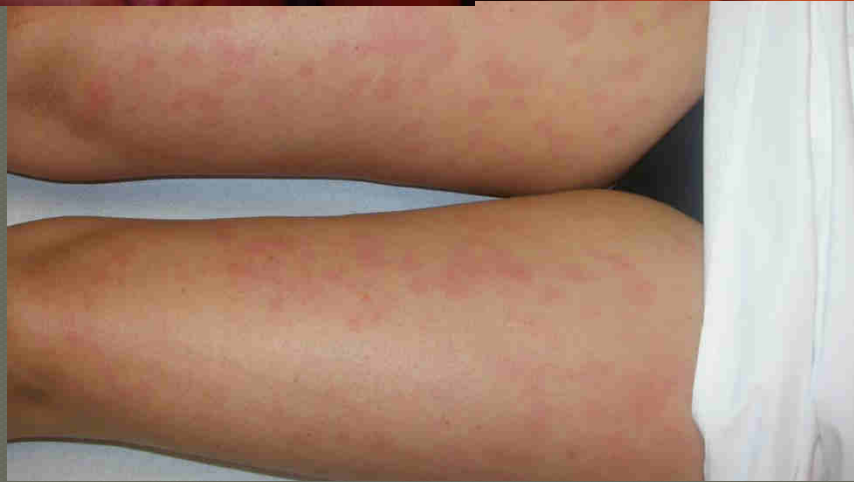

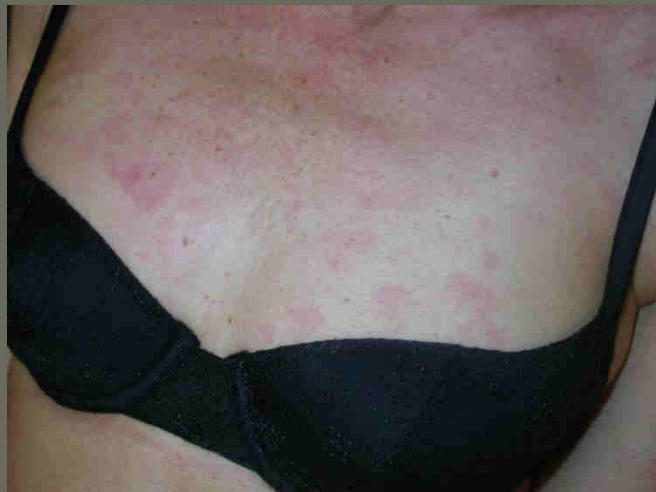

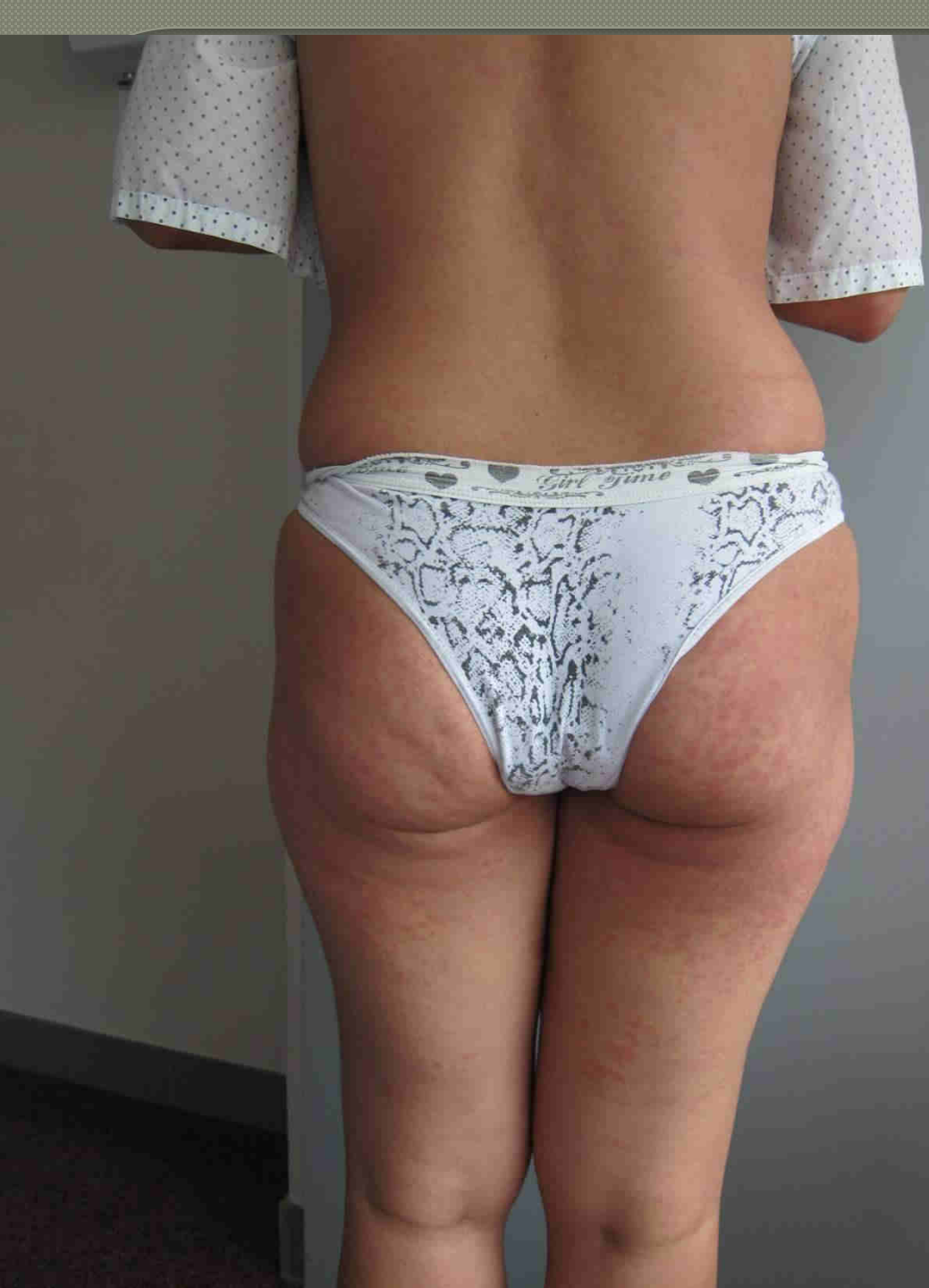

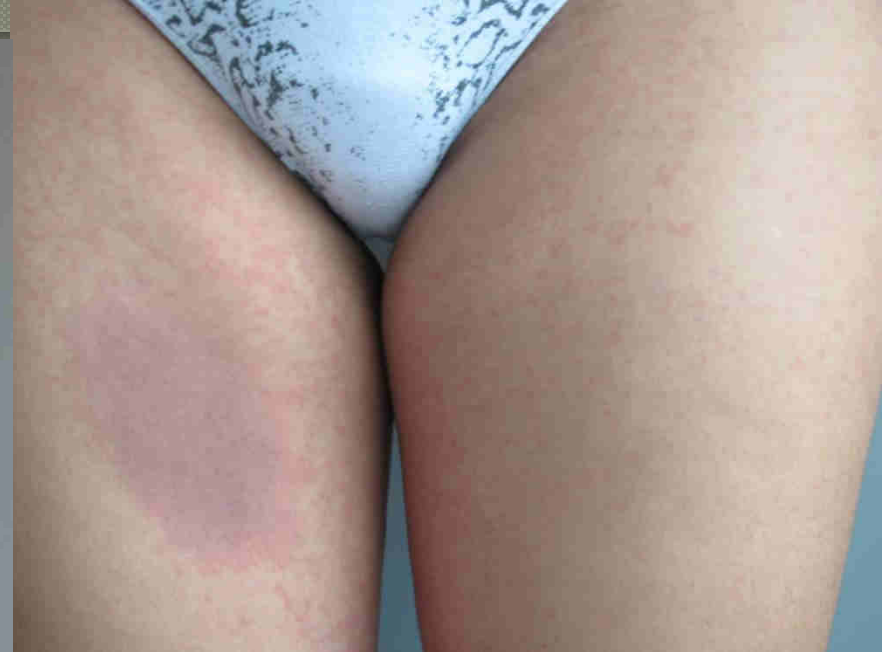

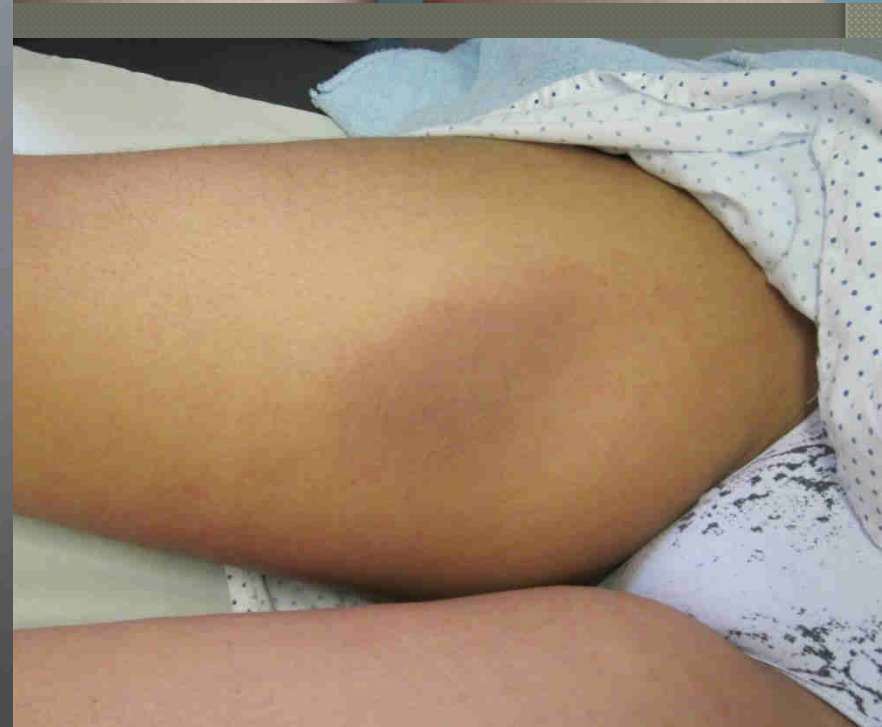

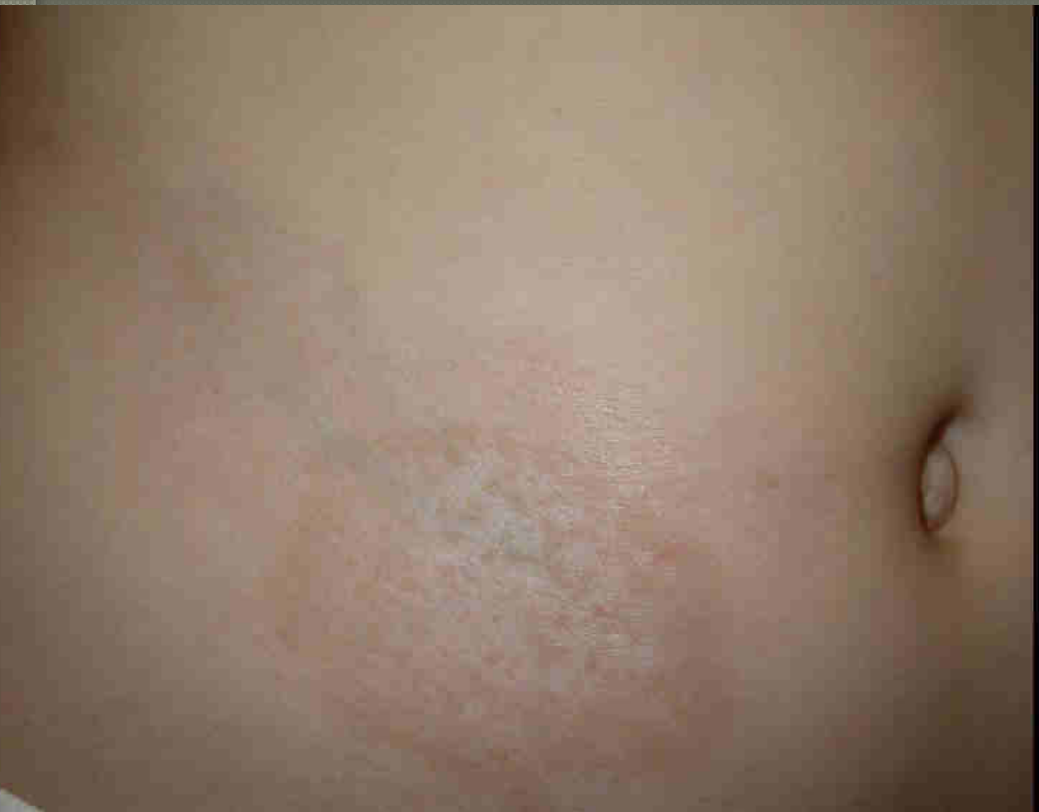

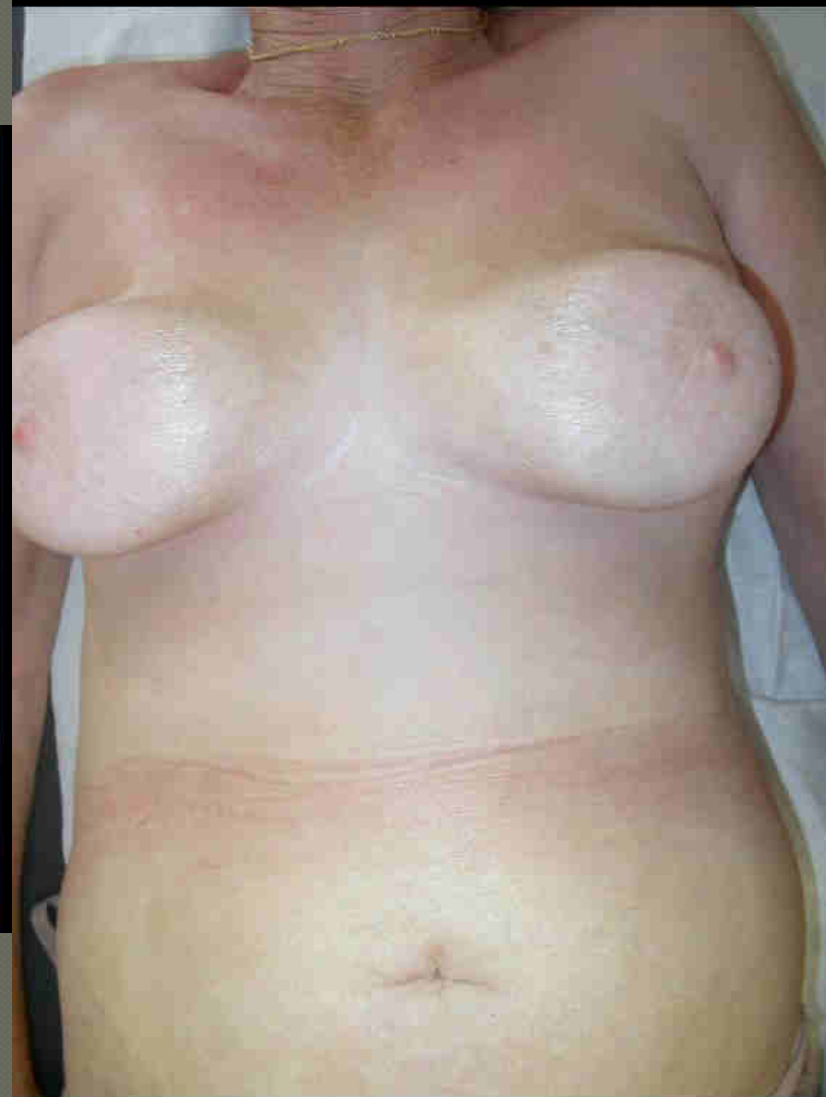

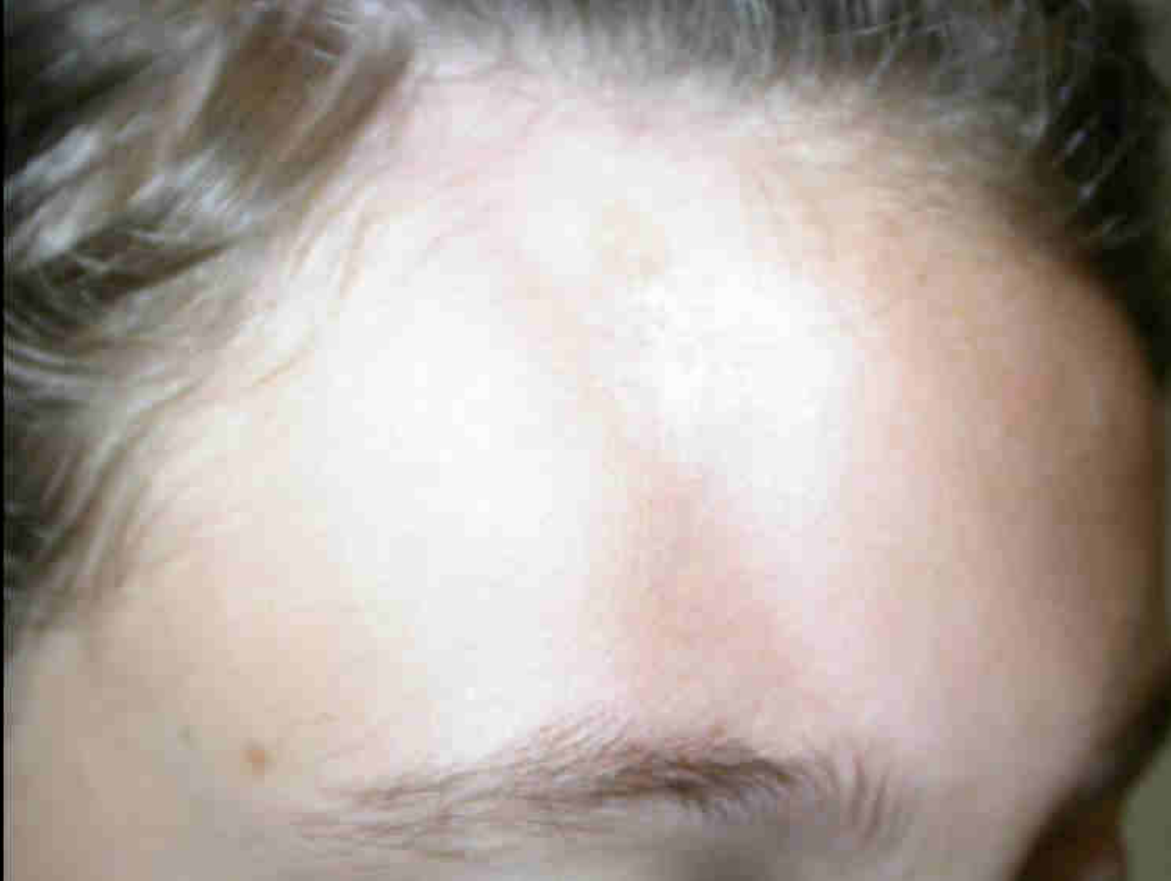

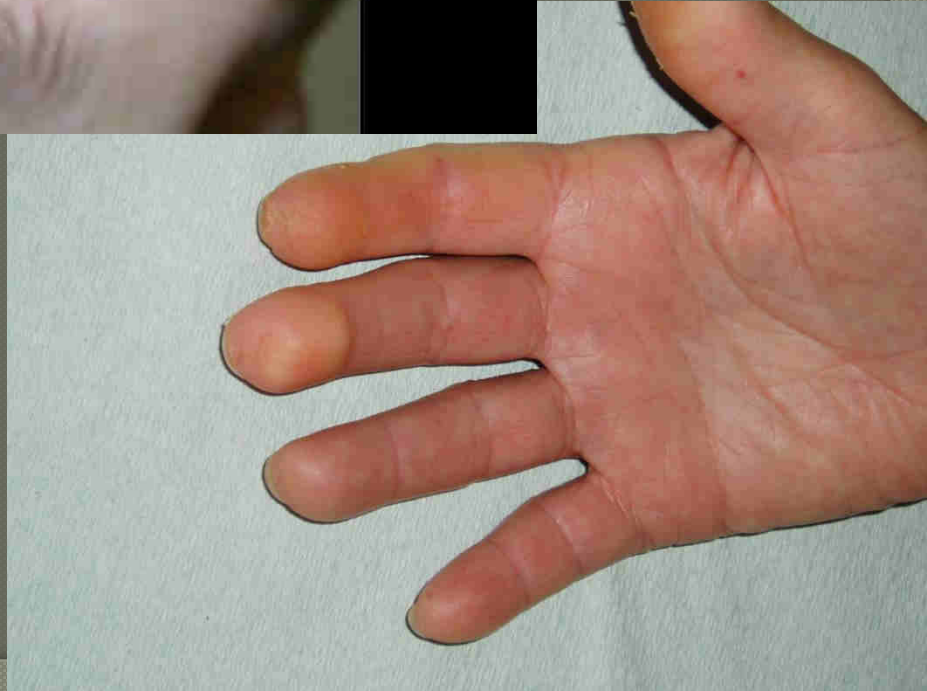

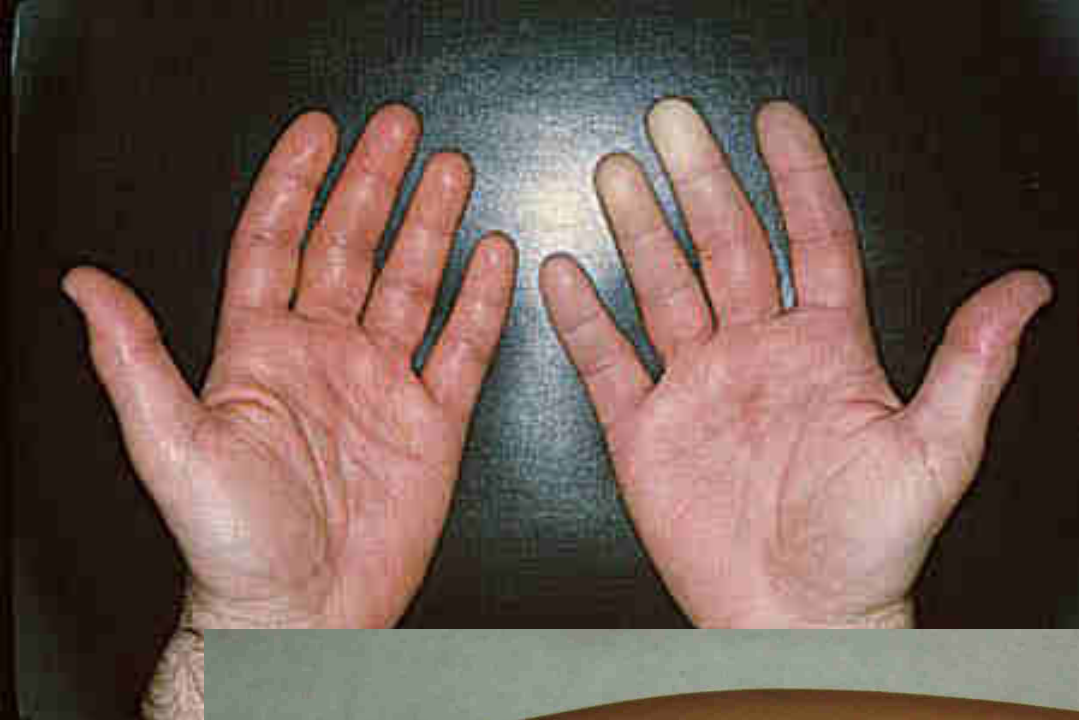

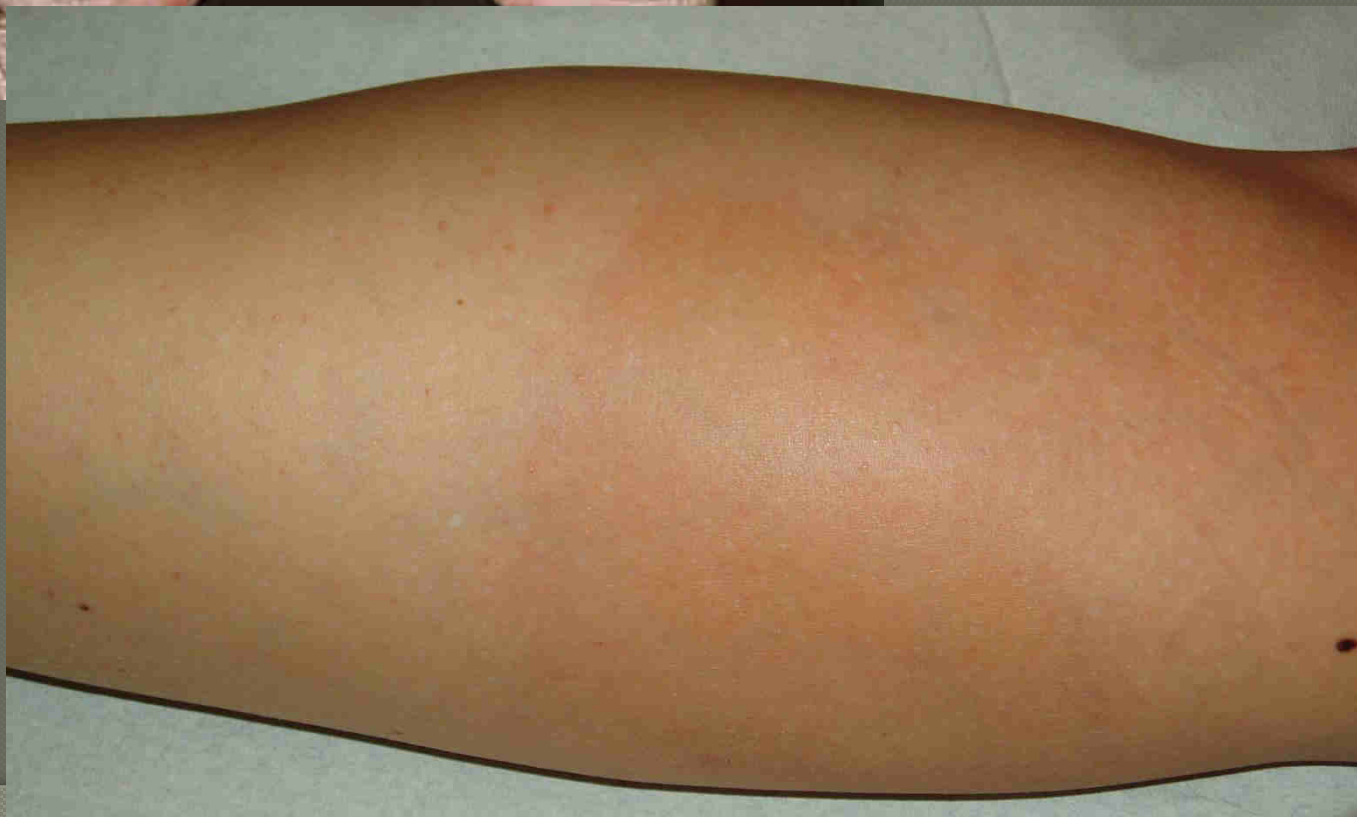

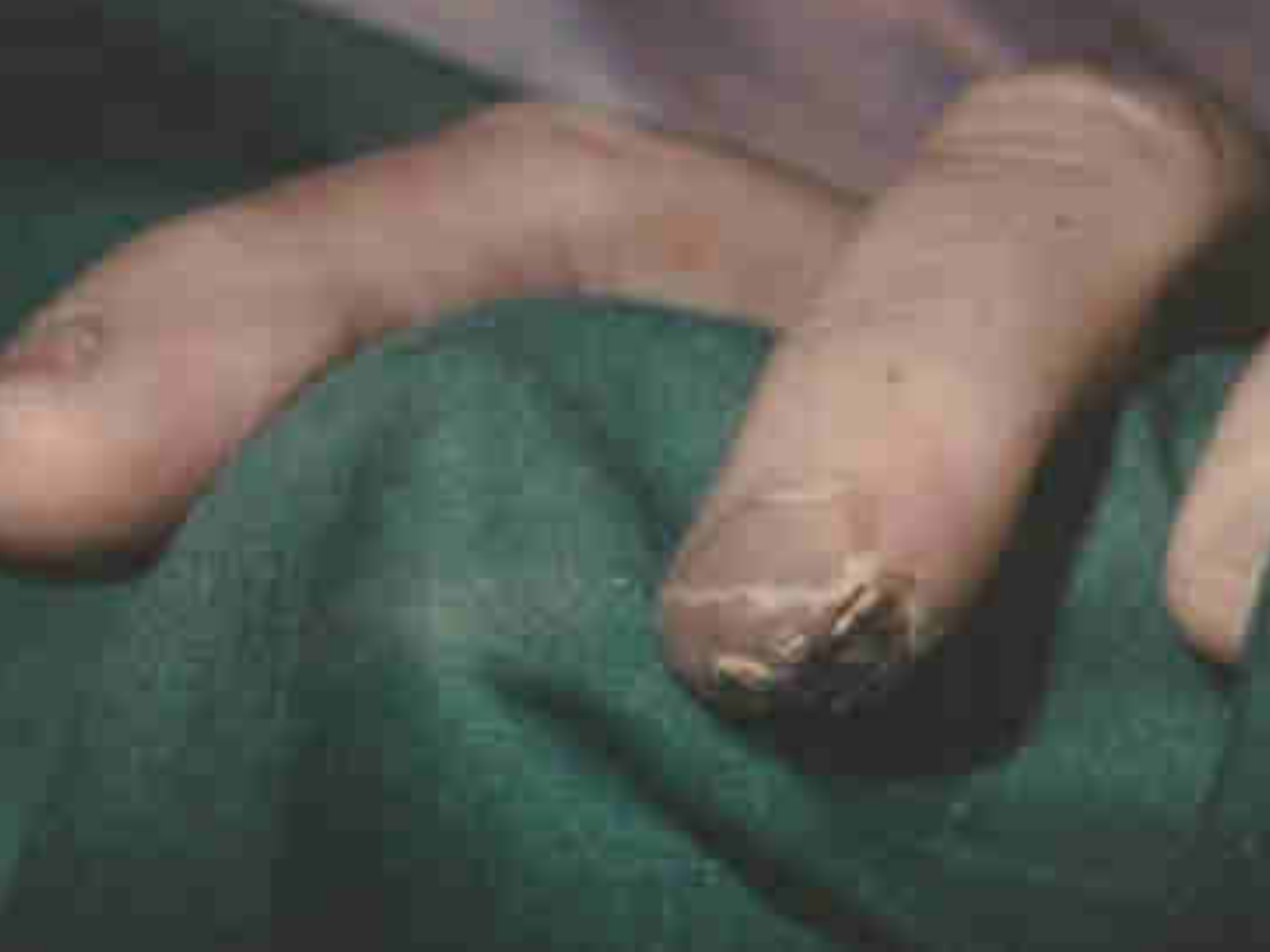

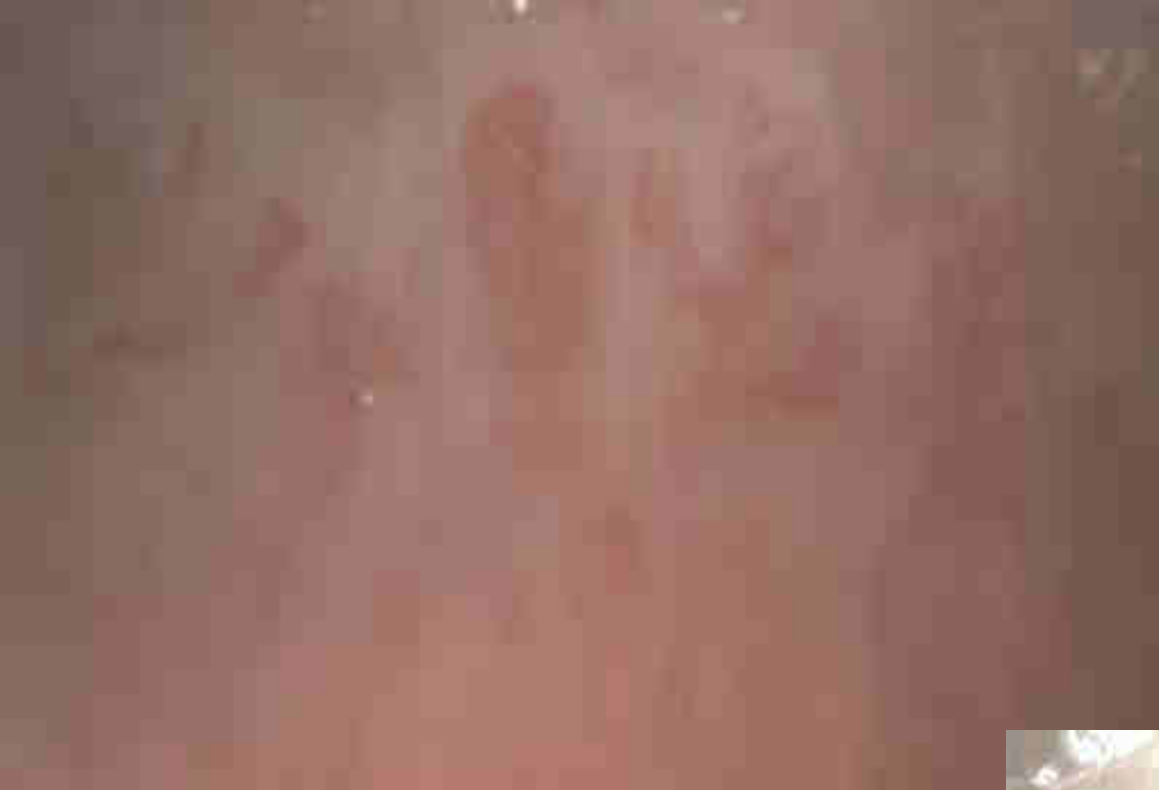

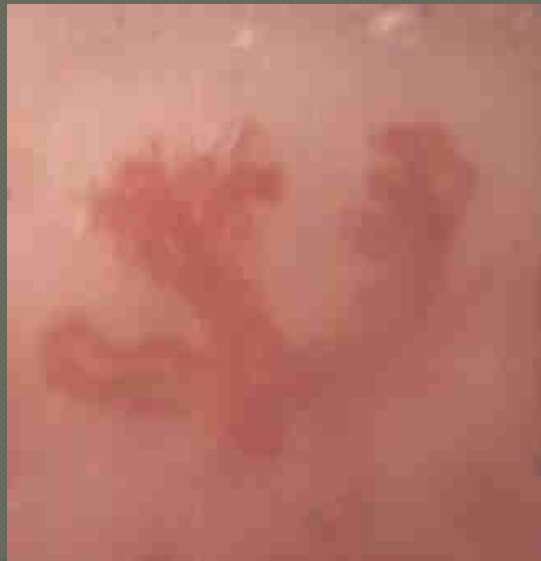

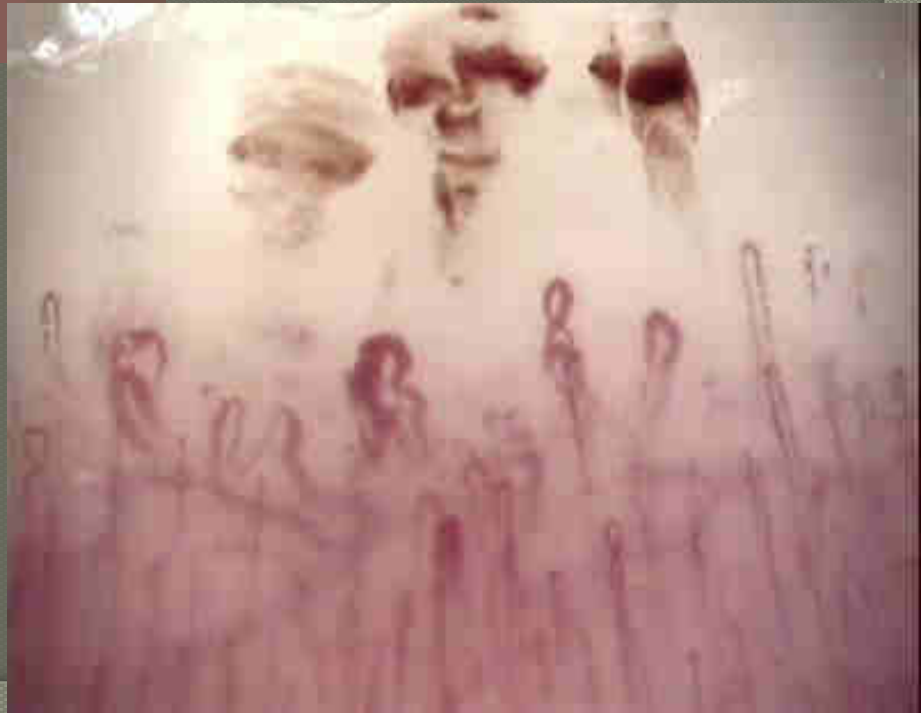

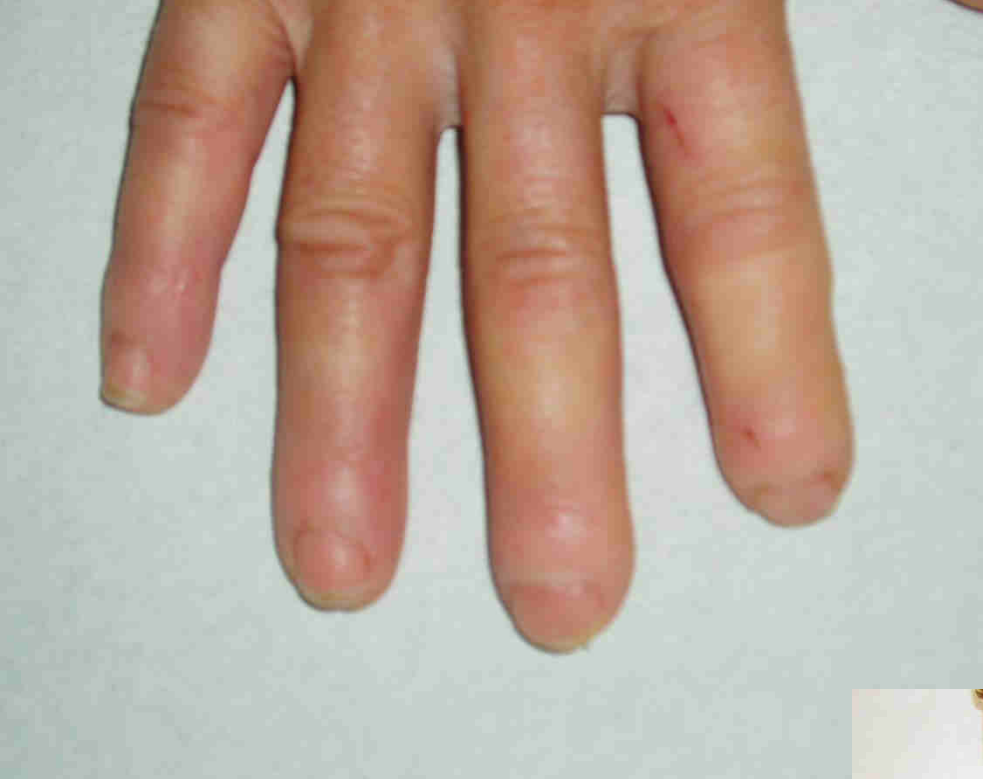

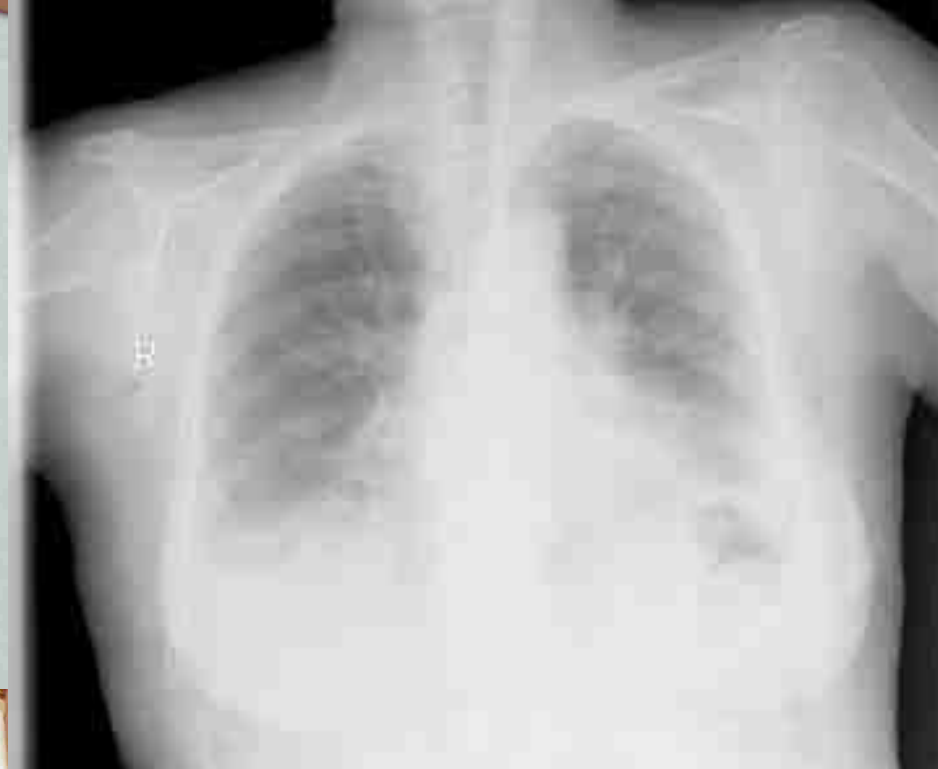

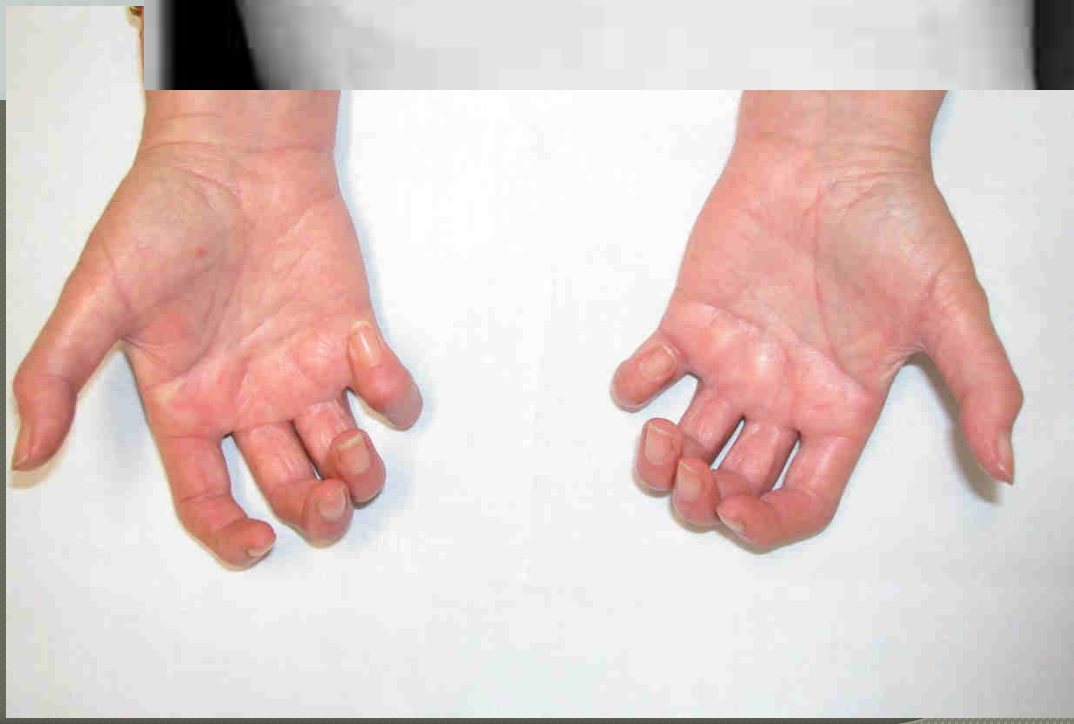

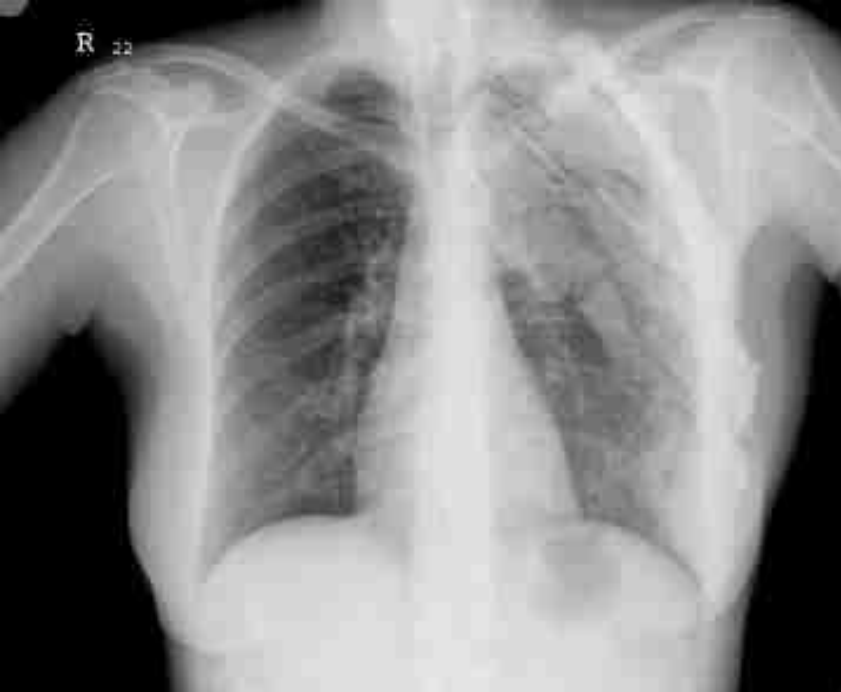

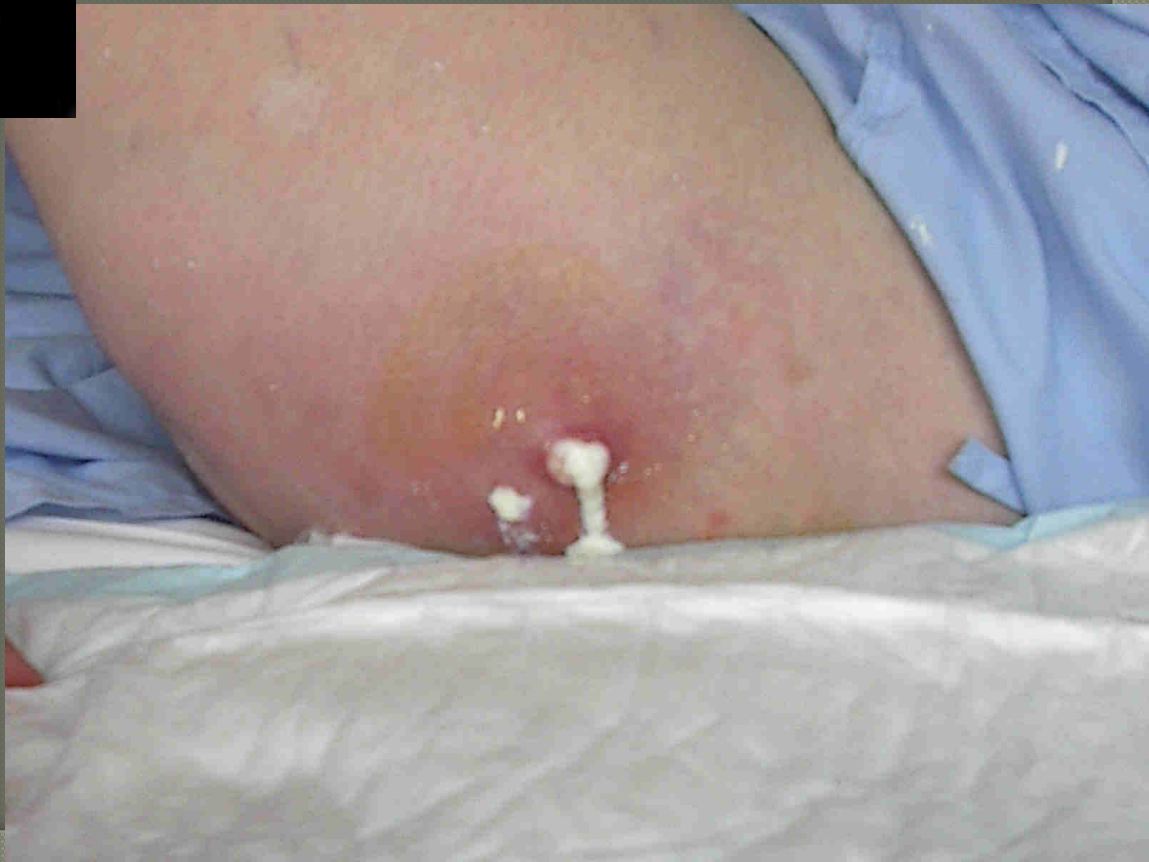

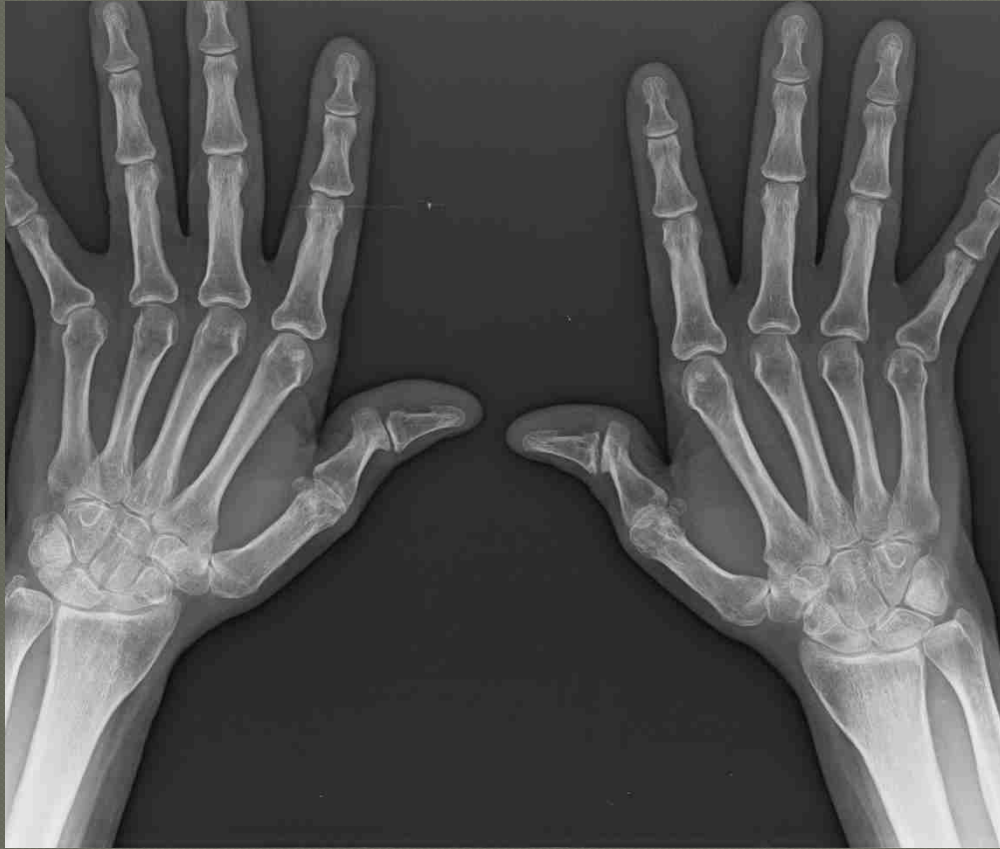

It's
Never
Lupus







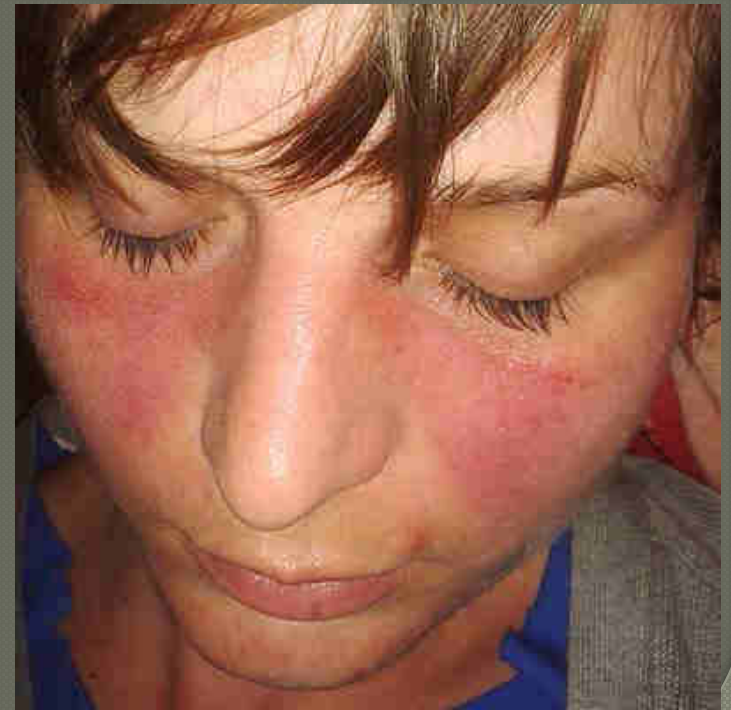

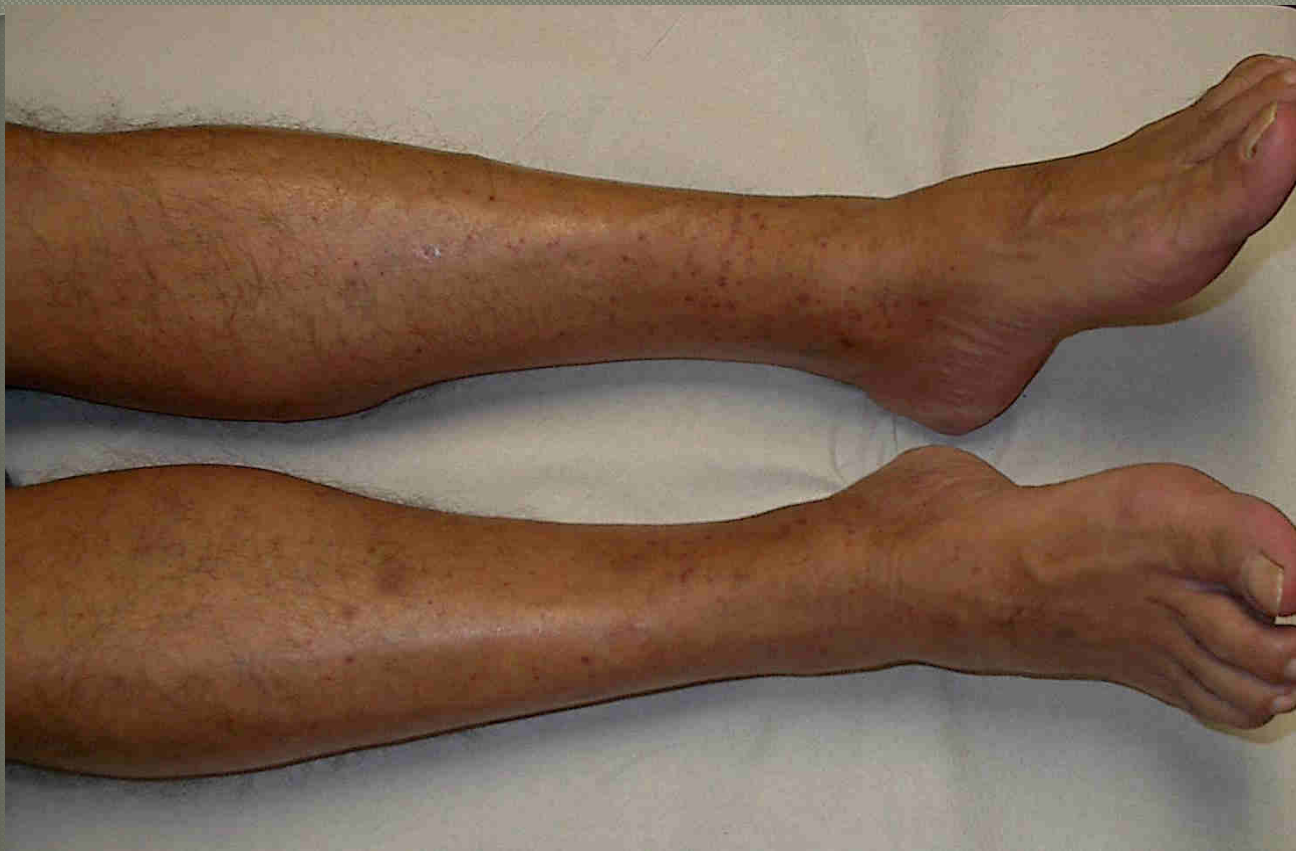

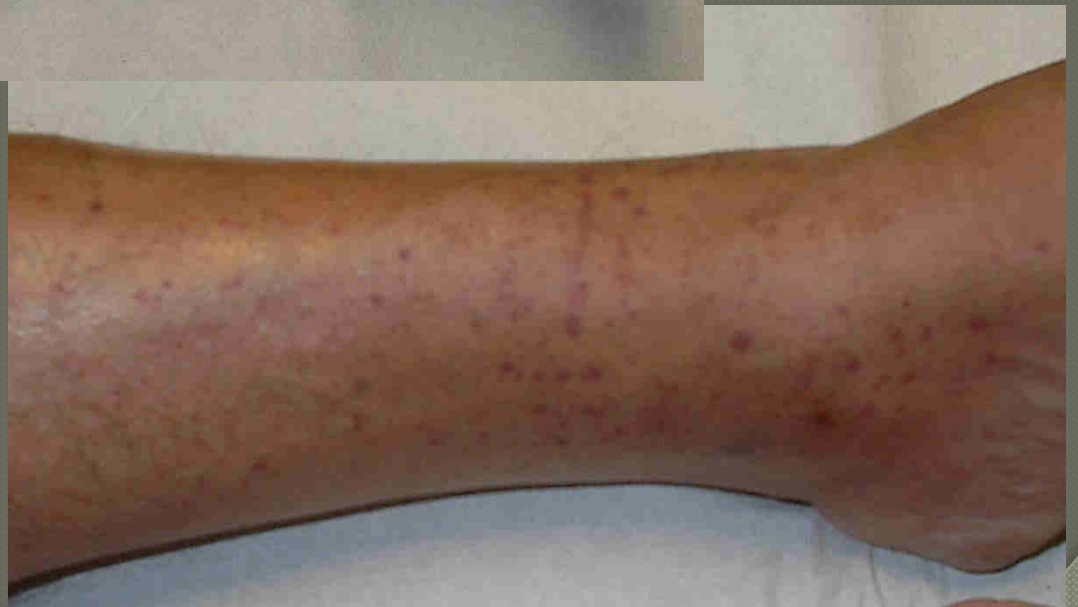

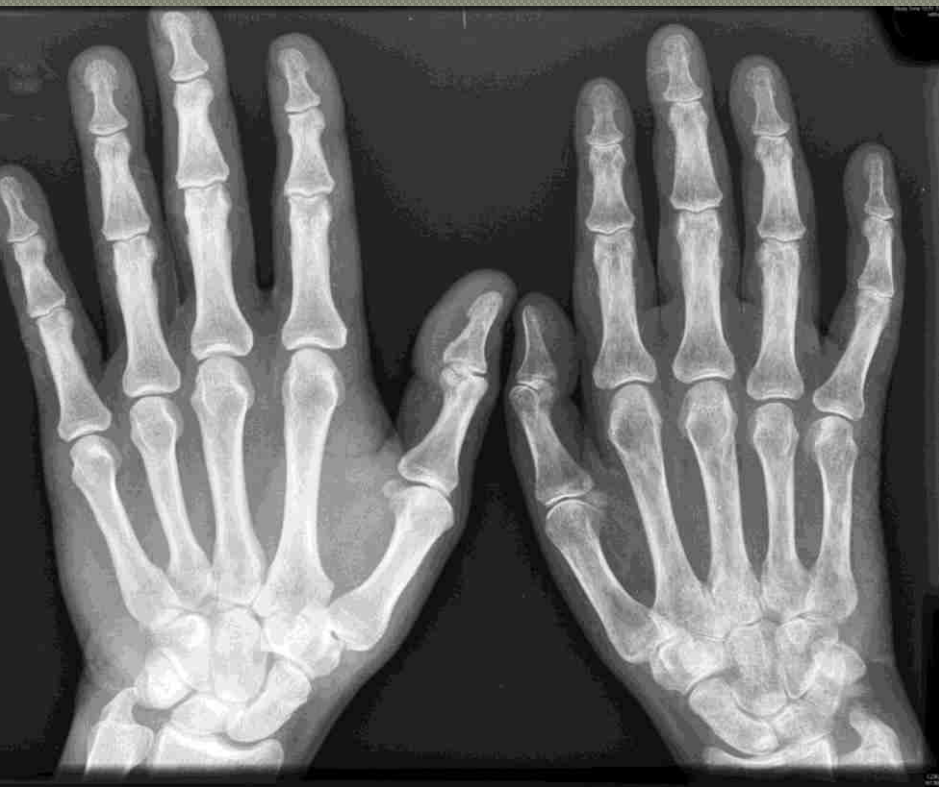

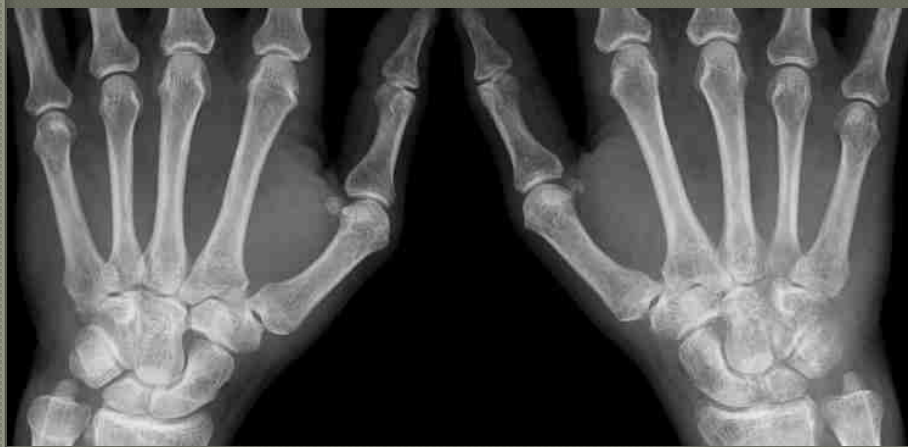

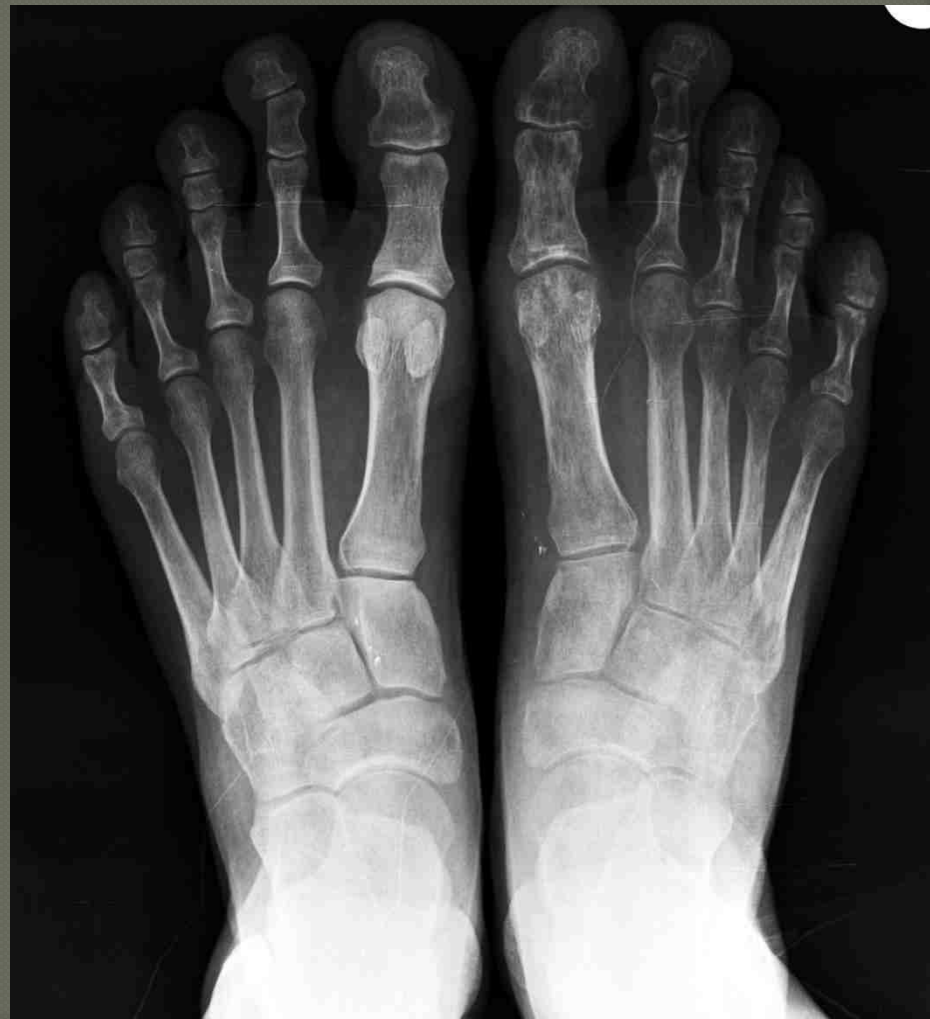

Algunos ejemplos

◉ LUPUS

- Ana de Inglaterra (Estuardo)
- Fernidand Marcos
- Luise May Ascott











Caridee English

Gracias por la atención
